

Unknown Musculoskeletal Tumor Cases Part C

Cases 21-29

James C. Wittig, MD
Orthopedic Oncologist
Sarcoma Surgeon
www.TumorSurgery.org

CASE #21

- 21 yo male
- Progressive pain in the right shoulder after he fell 4 weeks ago.











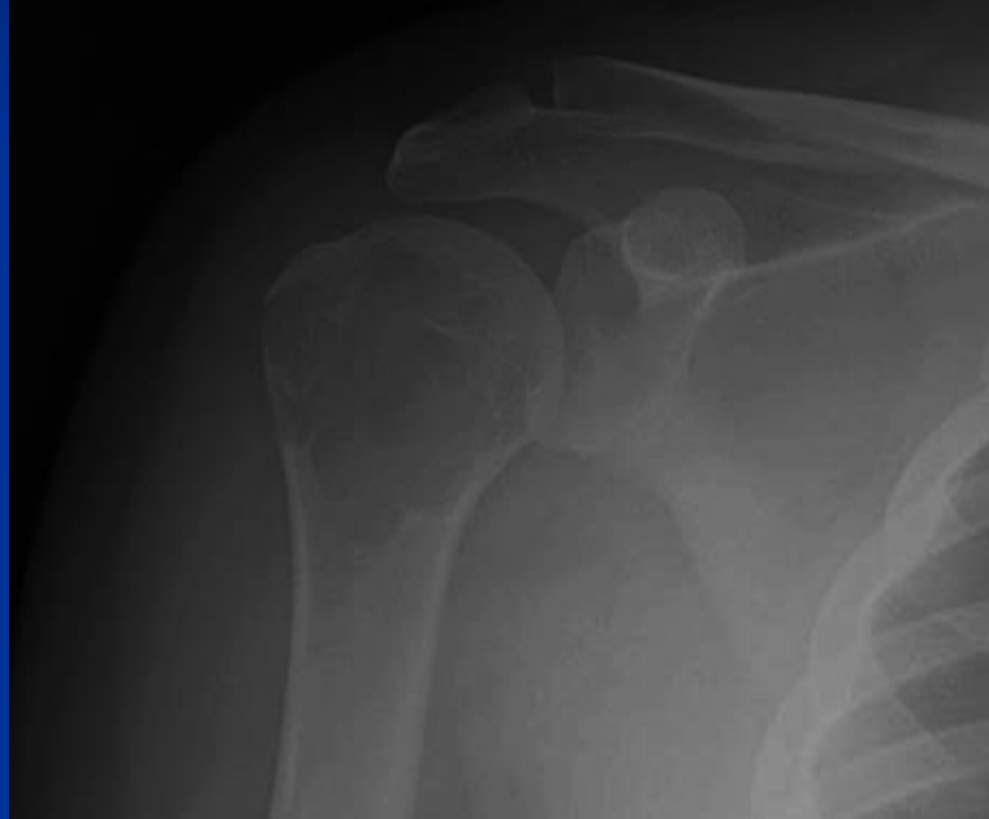

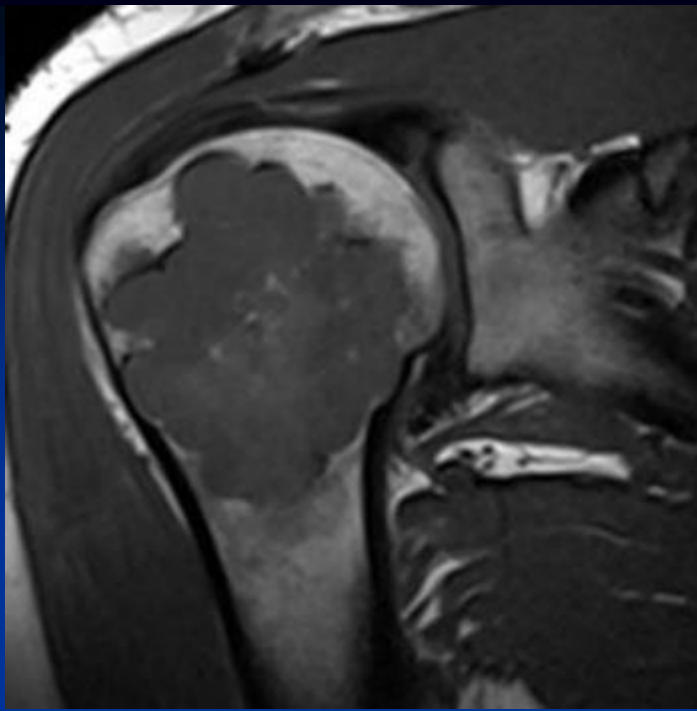

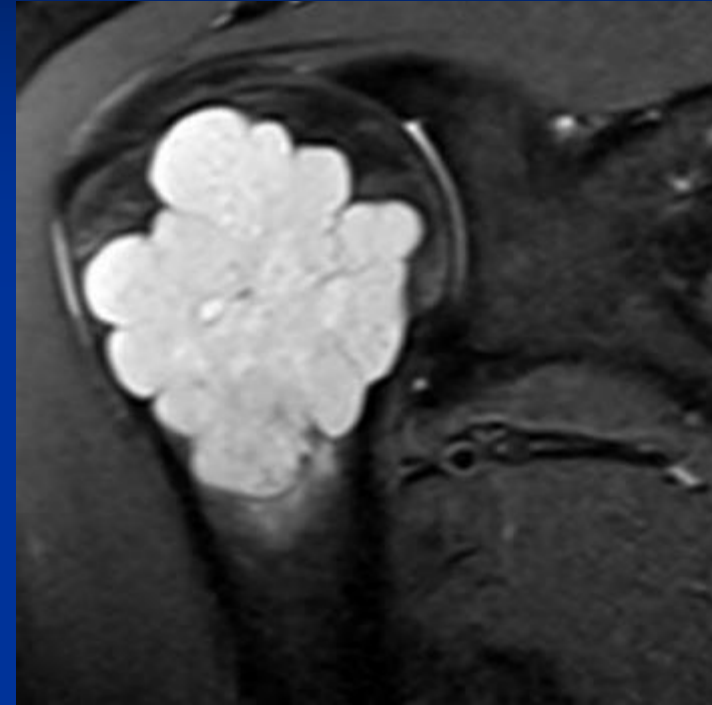

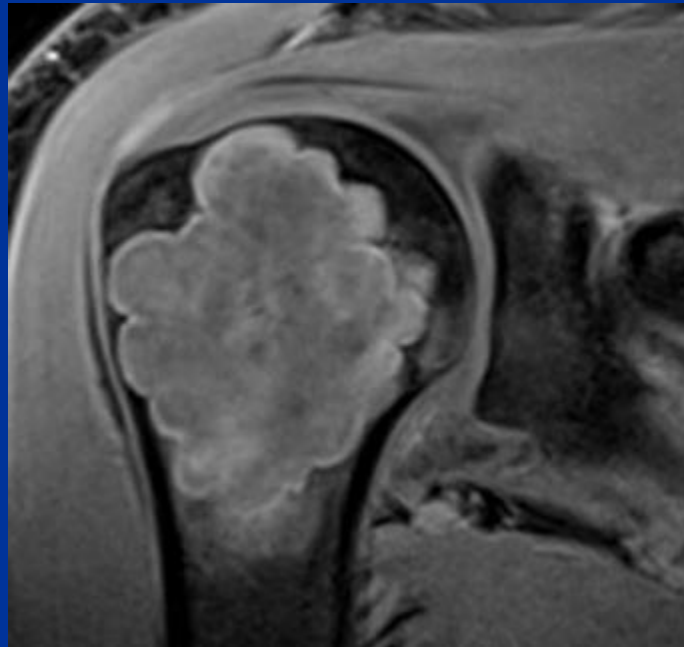

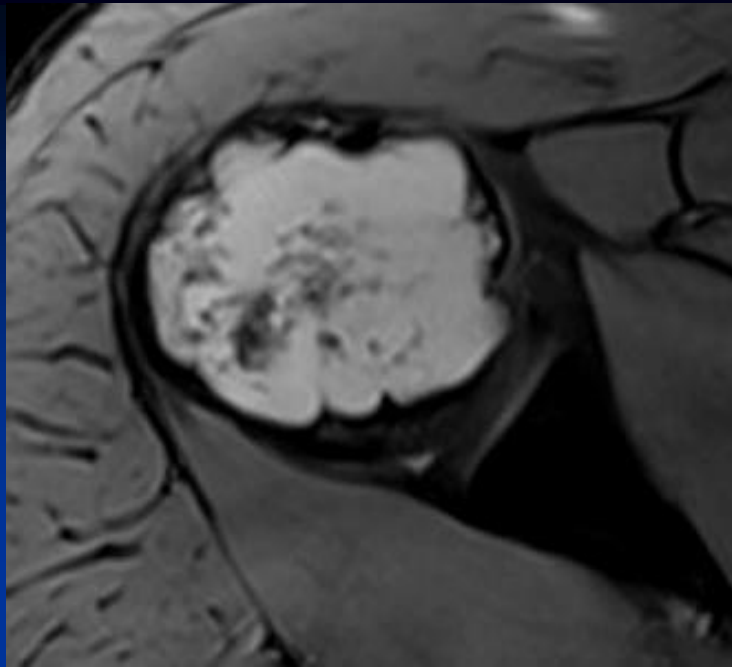

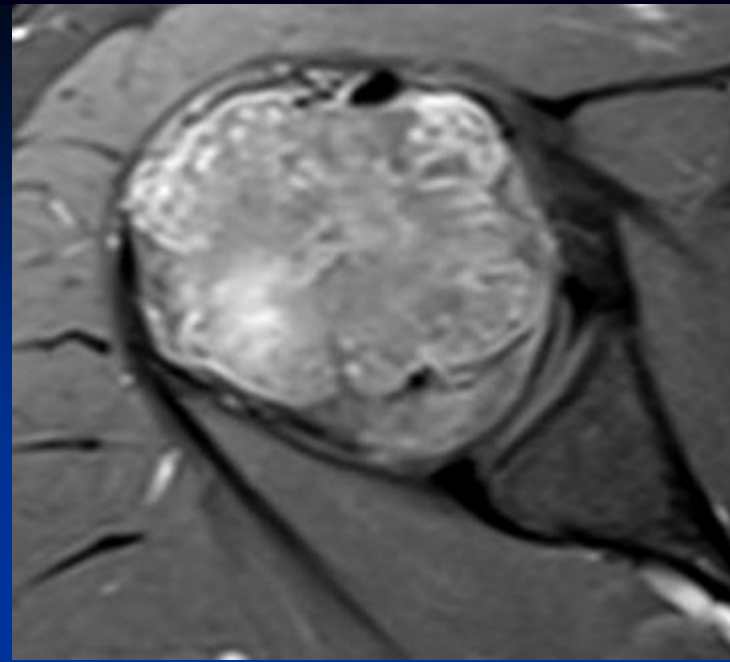

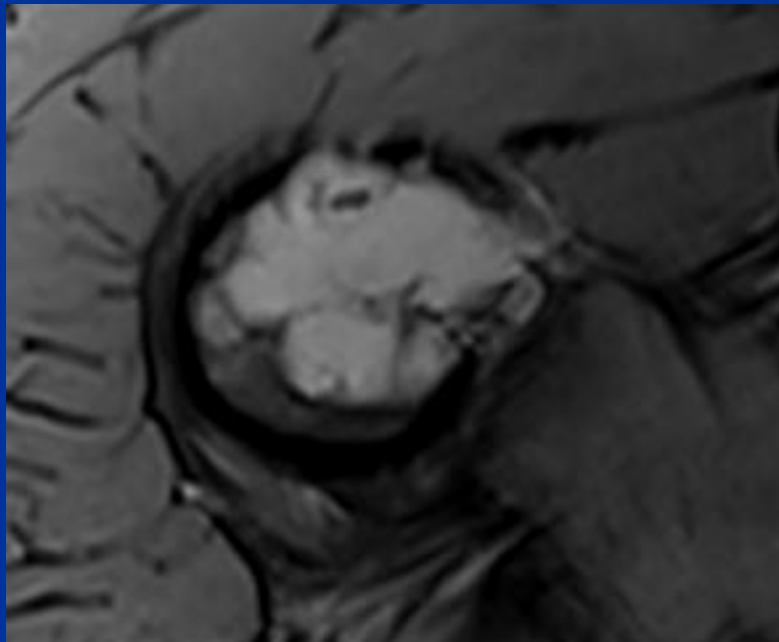

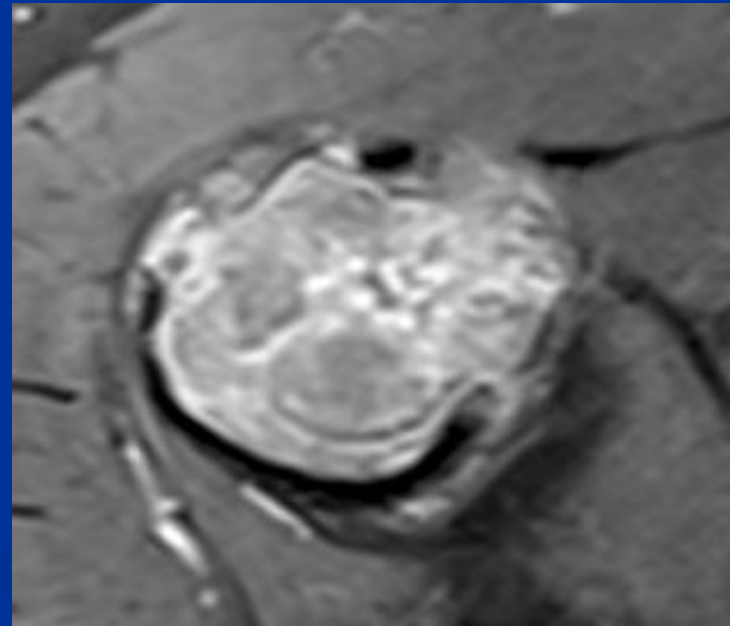

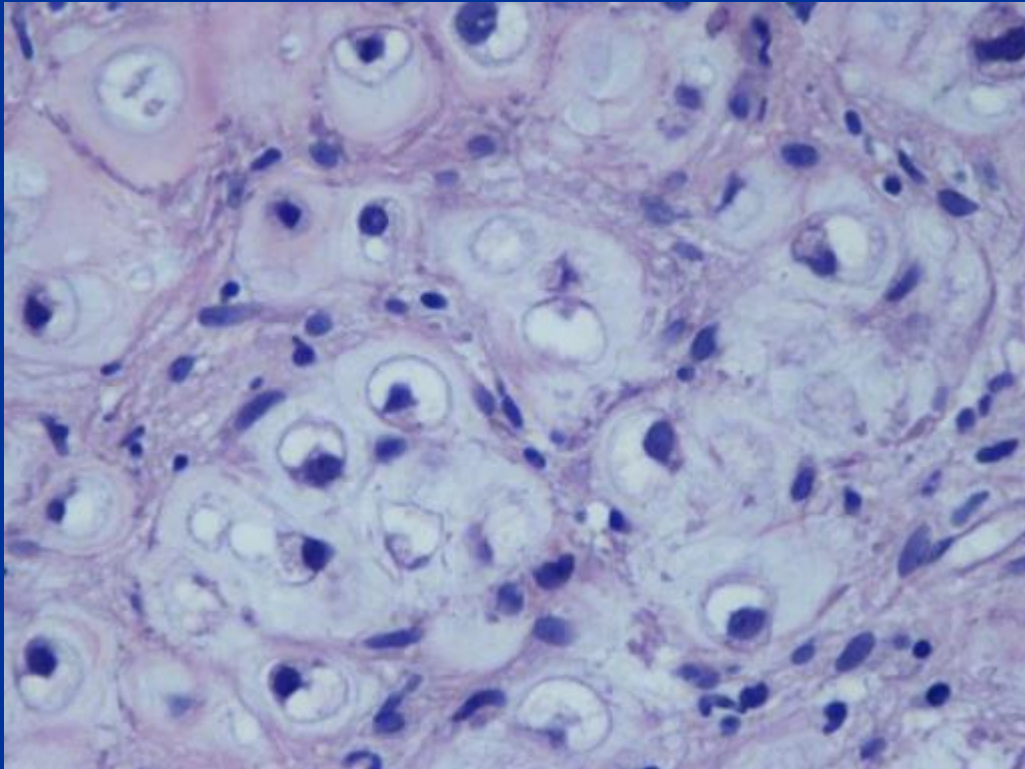

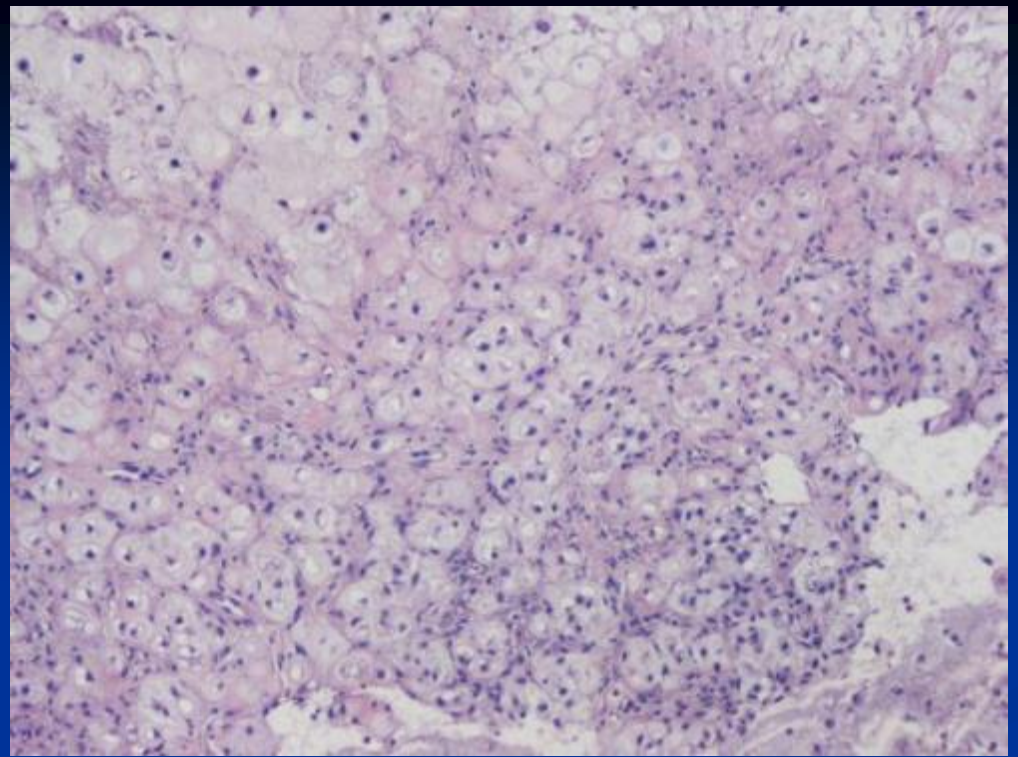

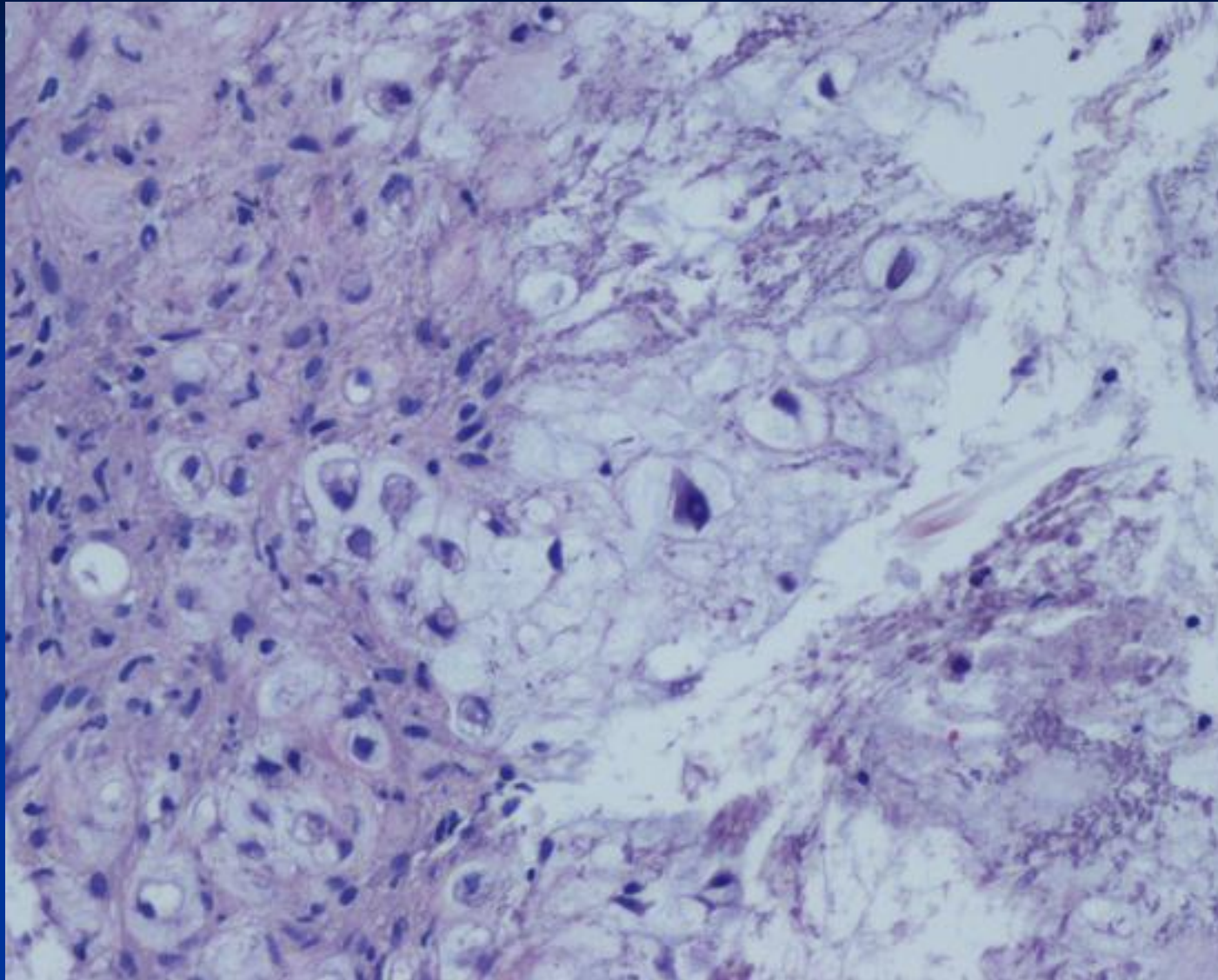

*Diagnosis Next

Wittig Orthopedic Oncology



Chondrosarcoma

grade 1/3

CASE #22

- 78 yo female
- Fracture of Right proximal humerus while performing PT











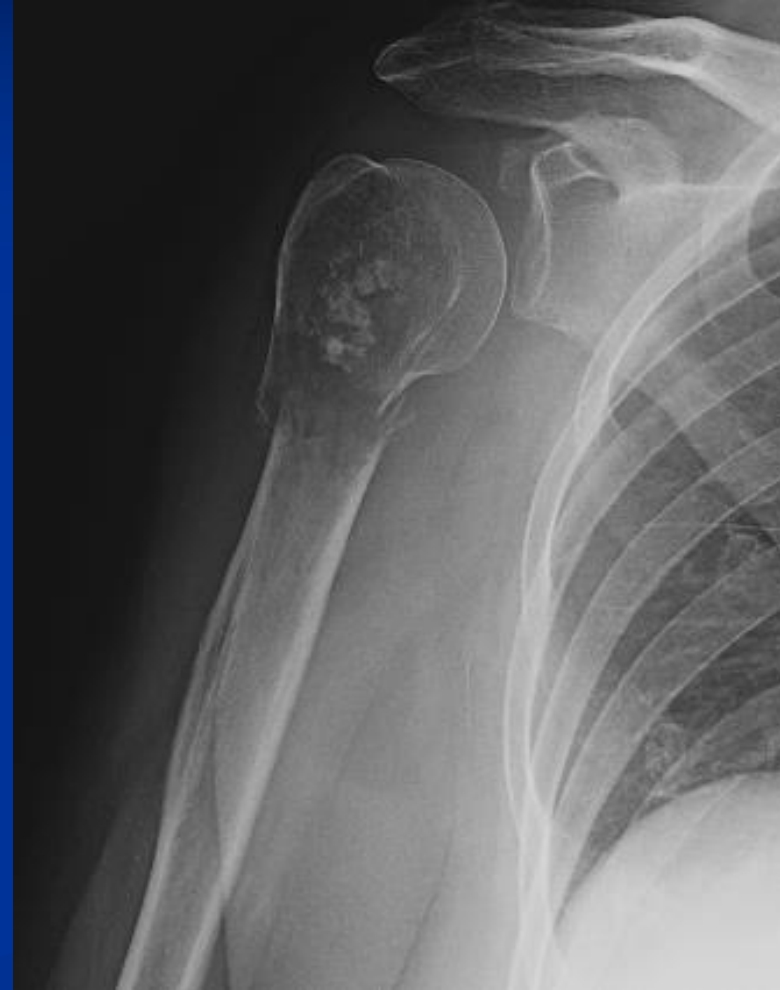

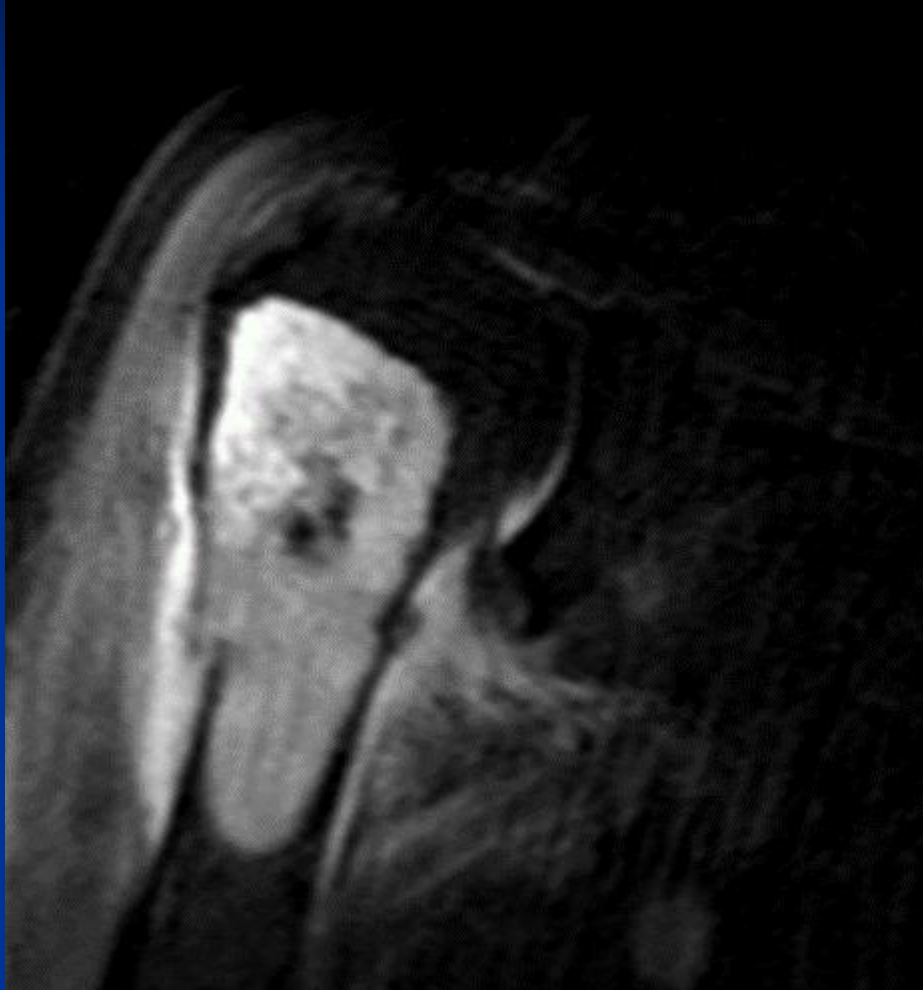

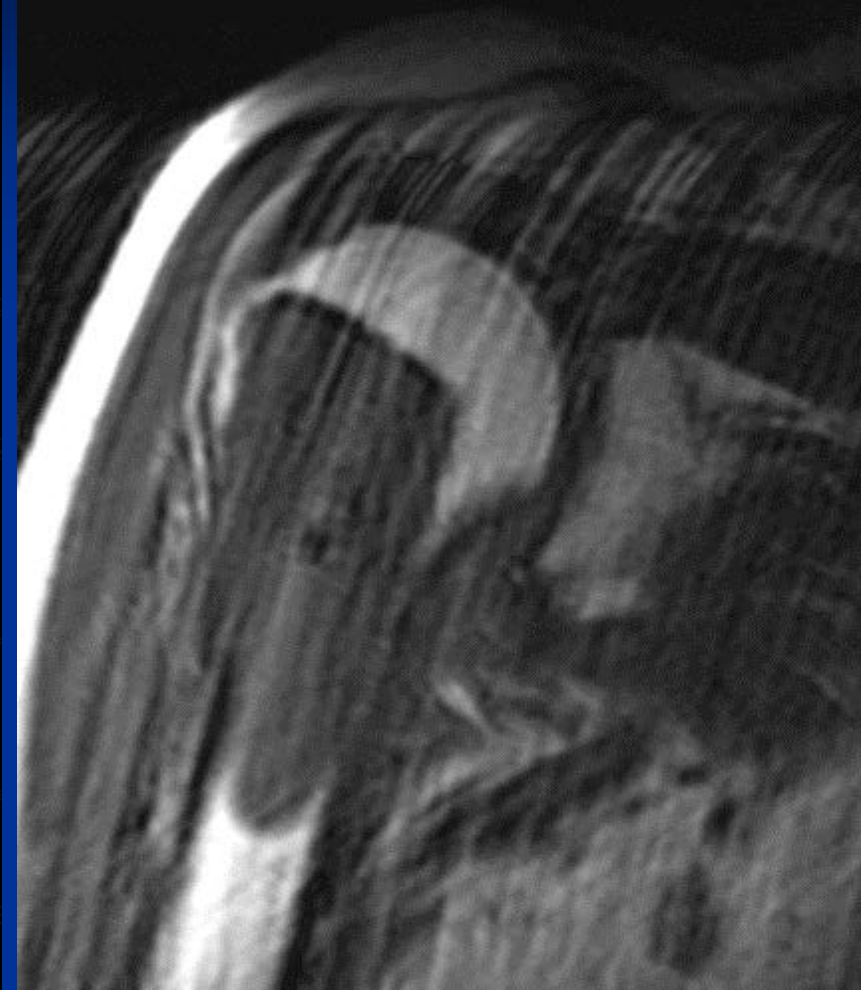



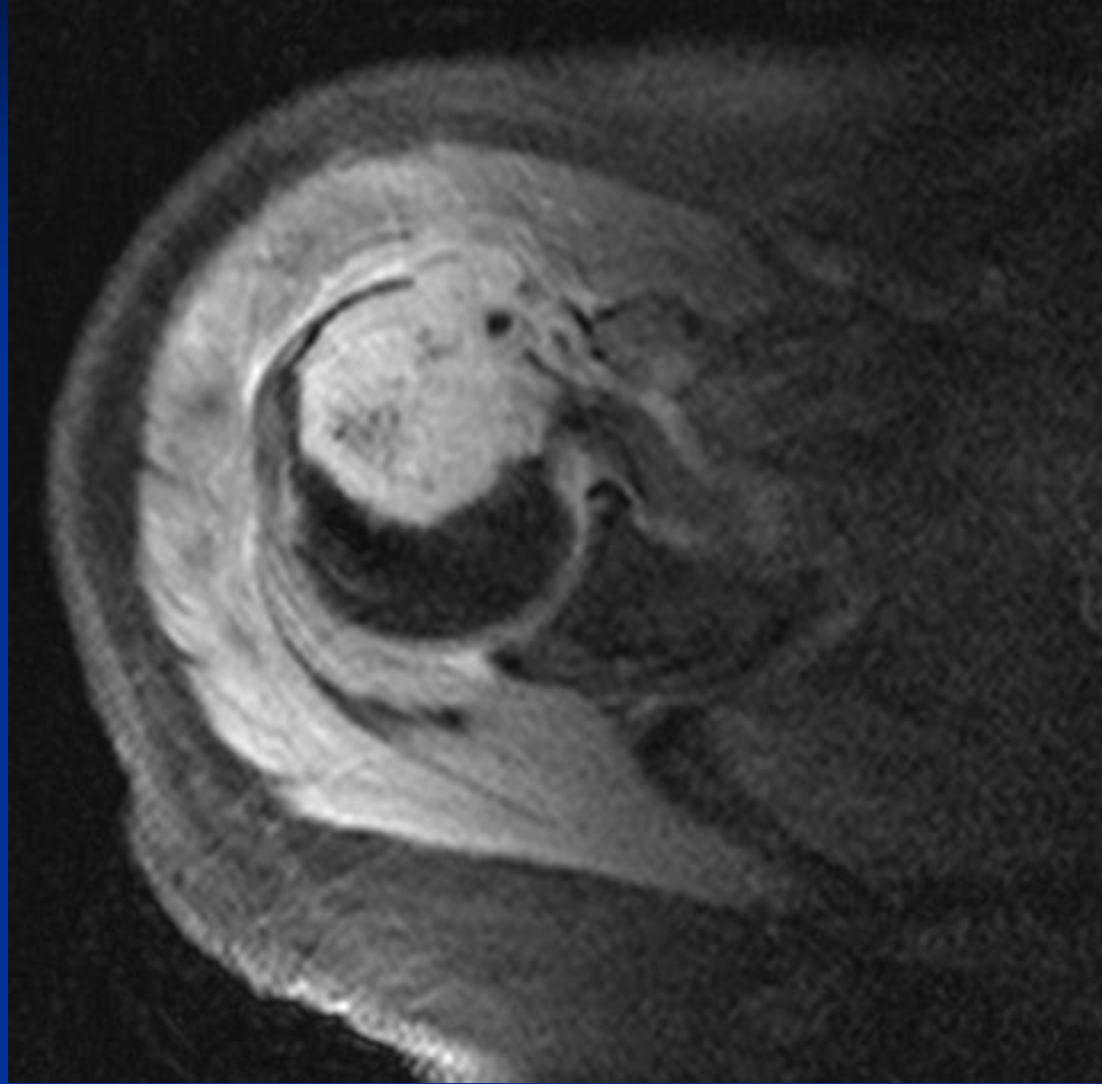

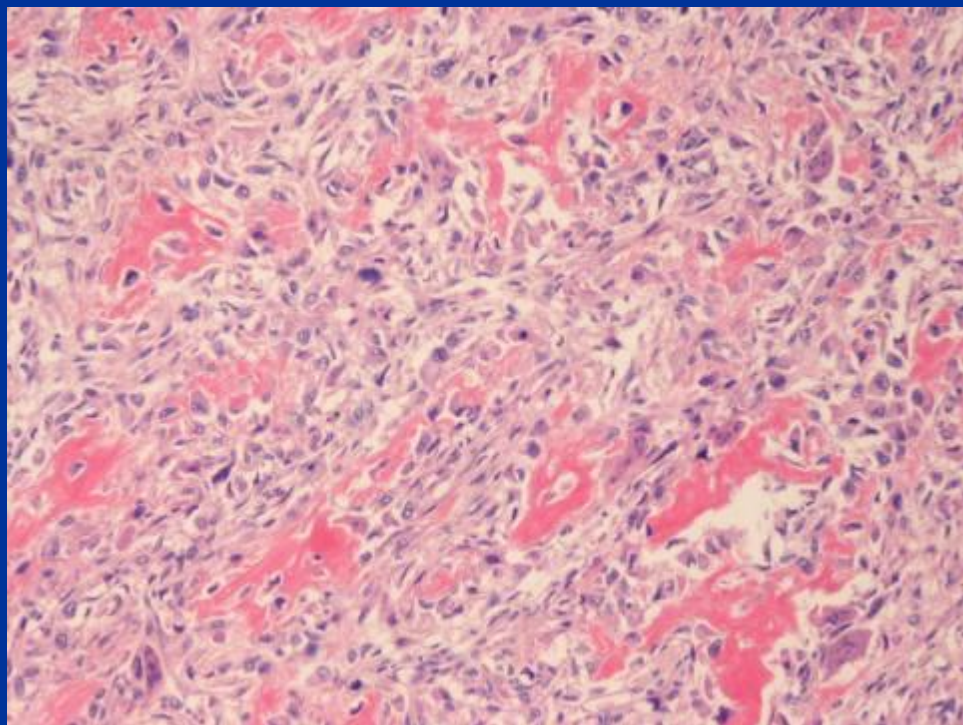

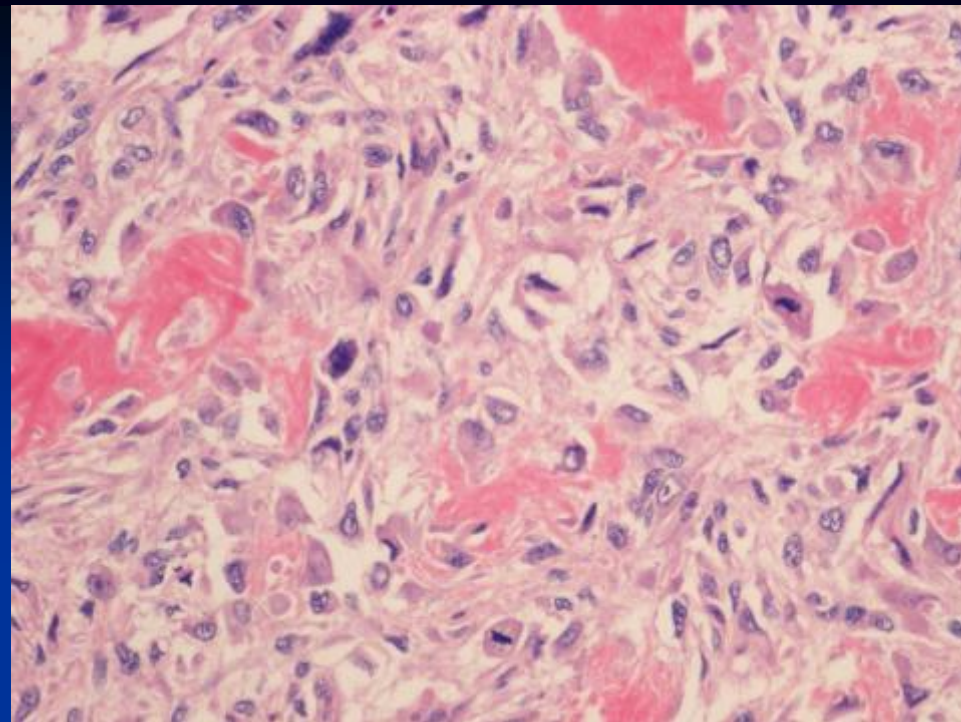

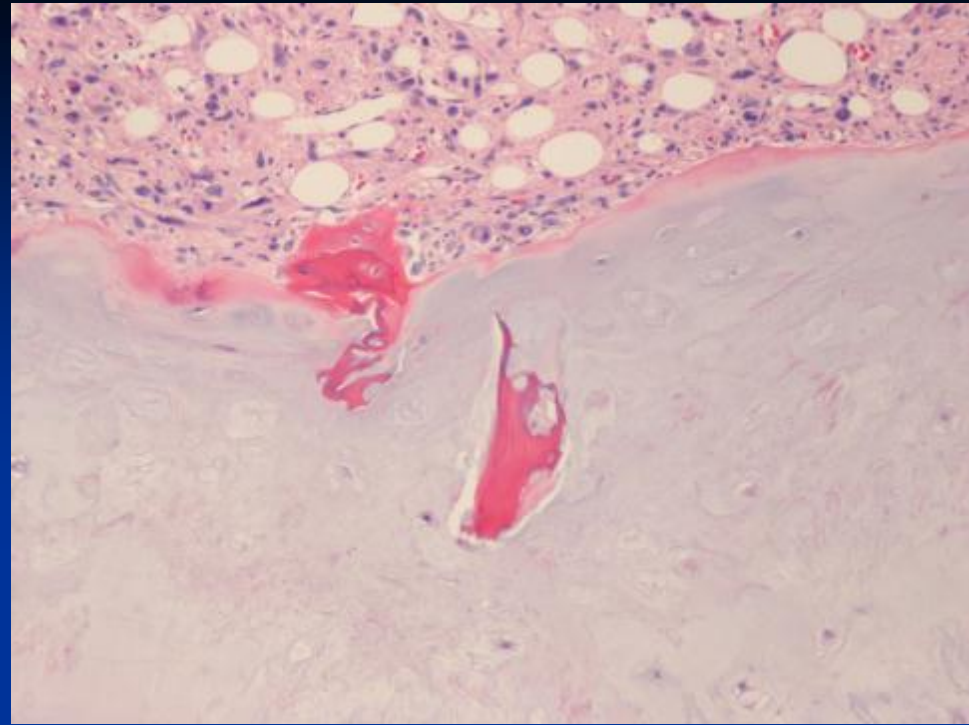

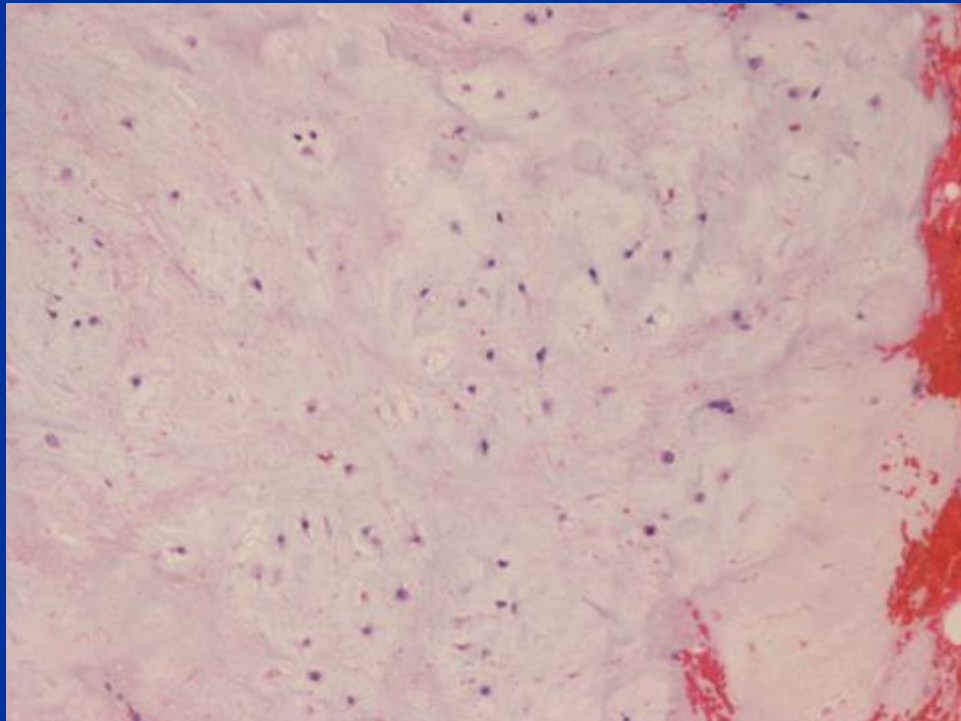

*Diagnosis Next



Dedifferentiated Chondrosarcoma



CASE #23

- 22 yo Female
- 6 months of progressive right knee pain

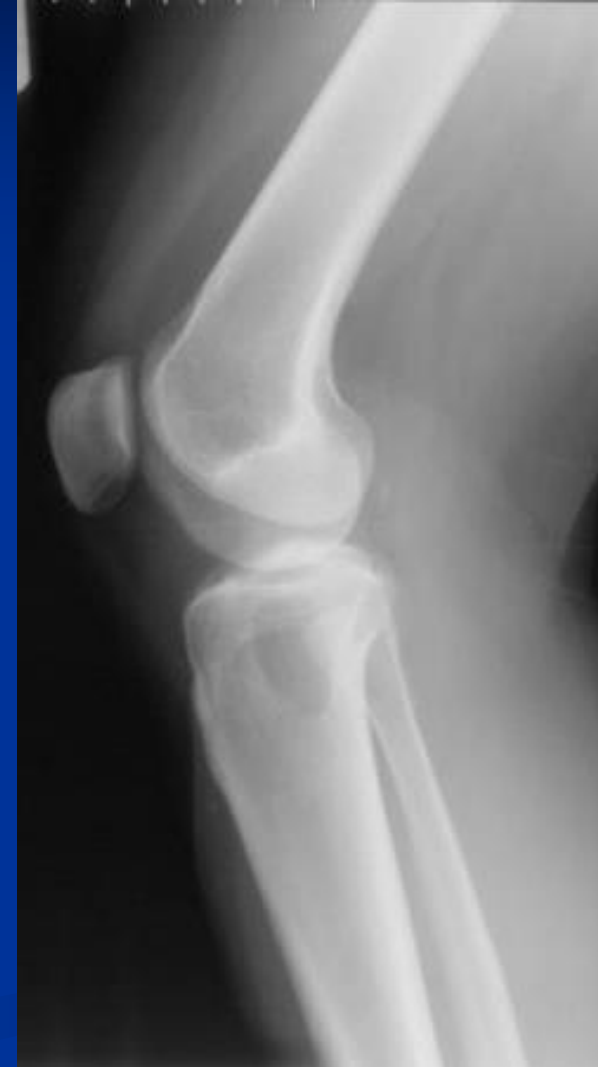

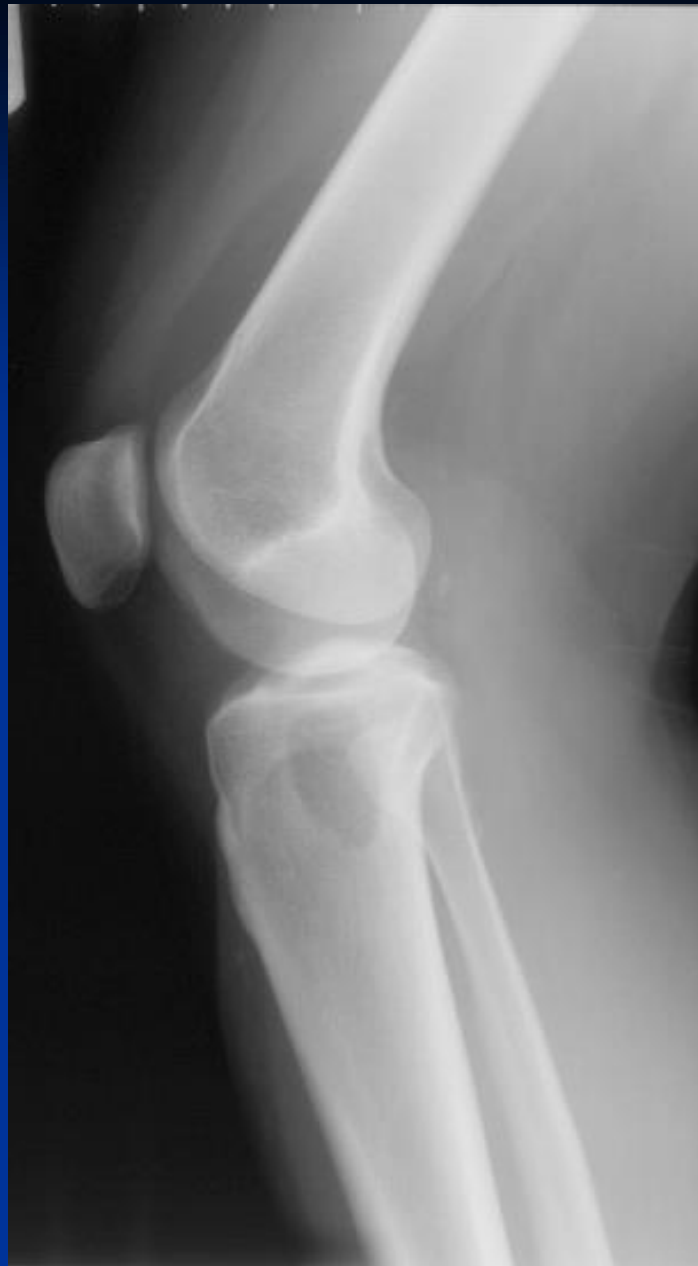

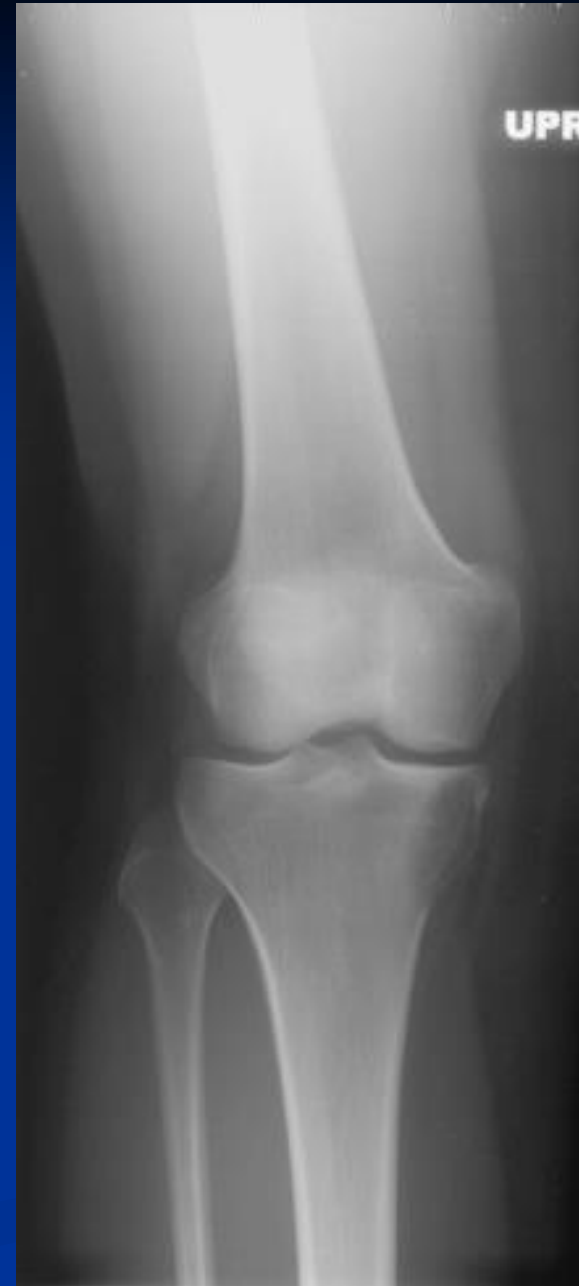

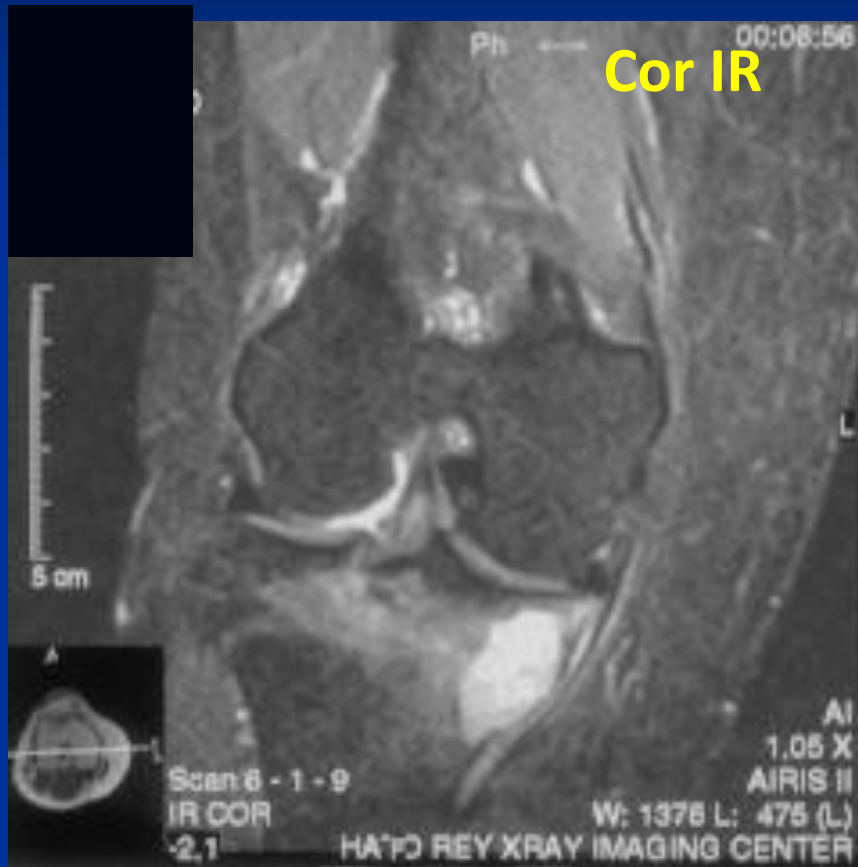

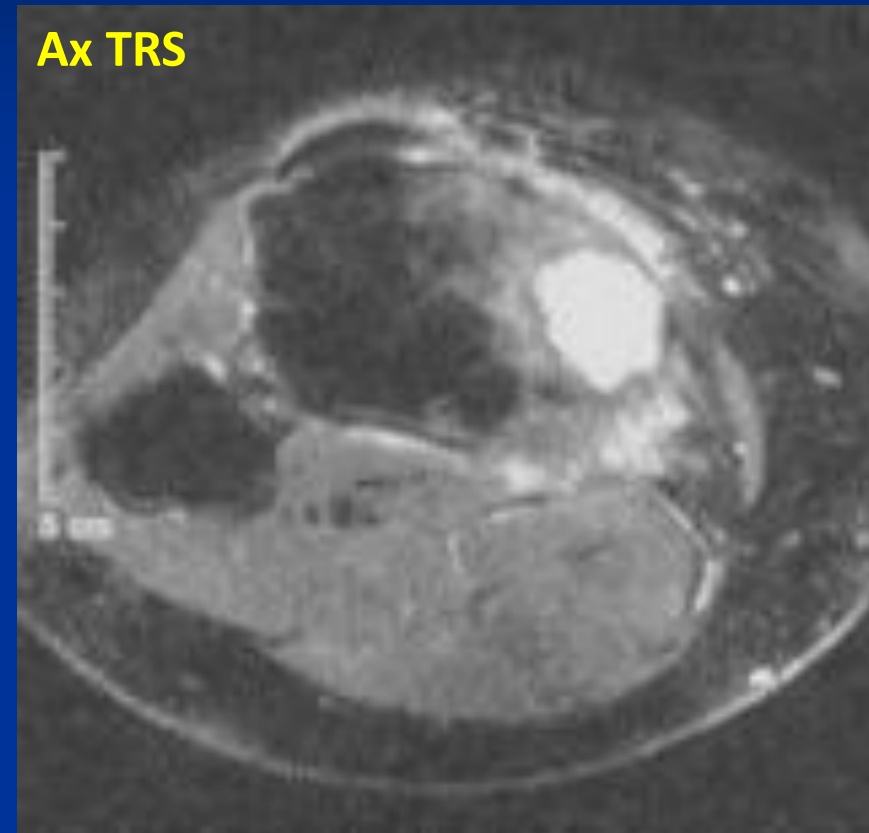

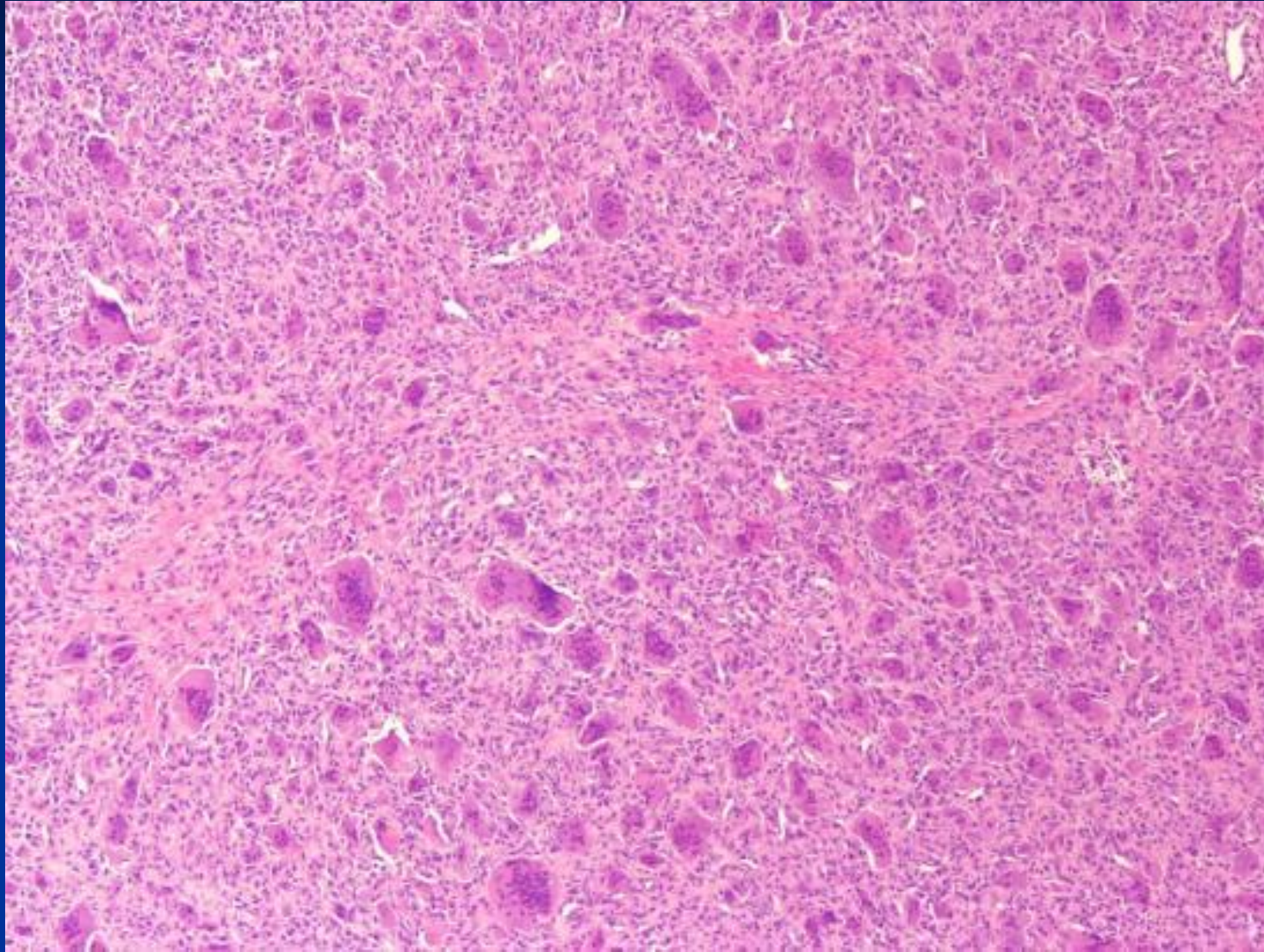

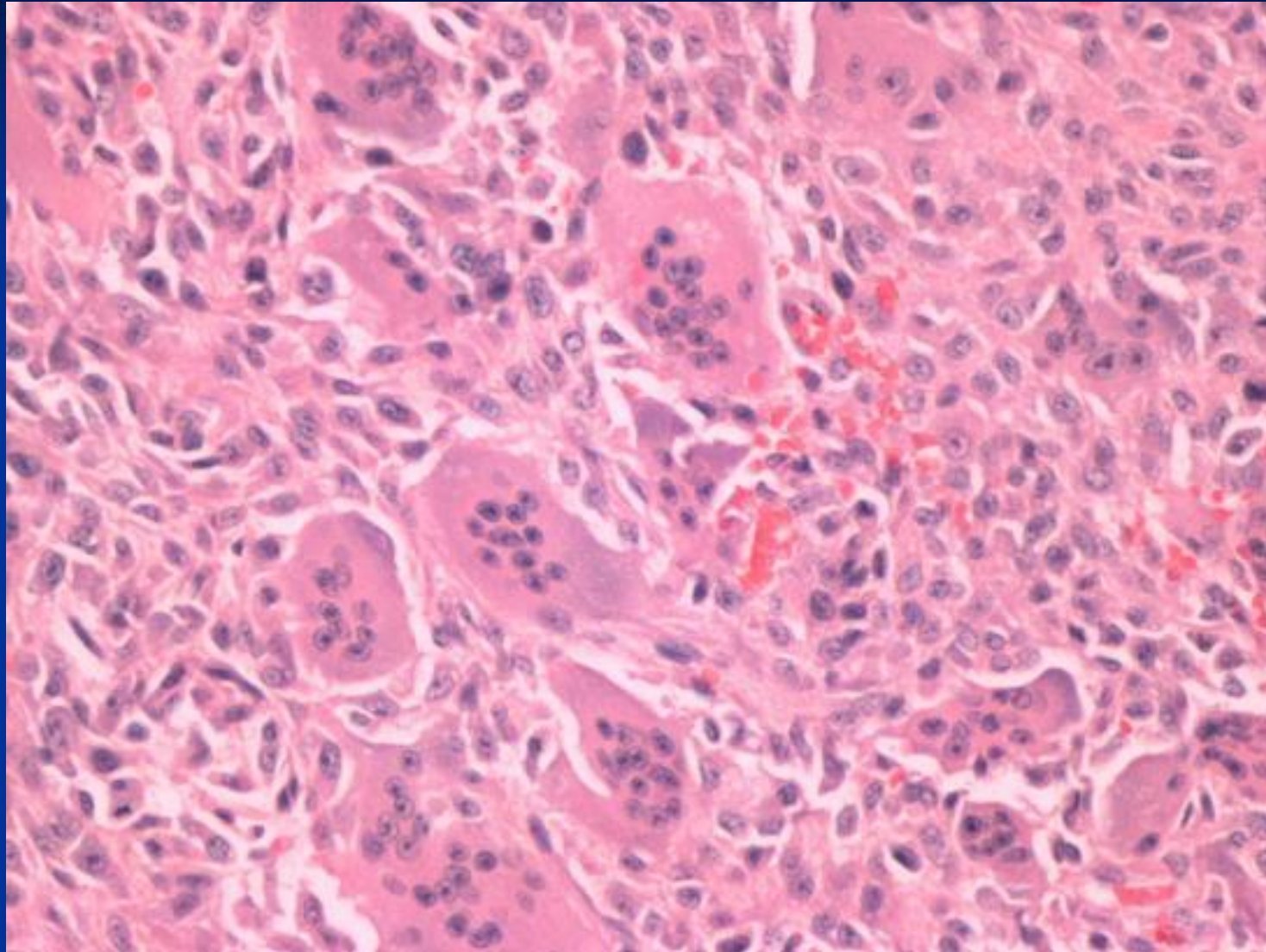

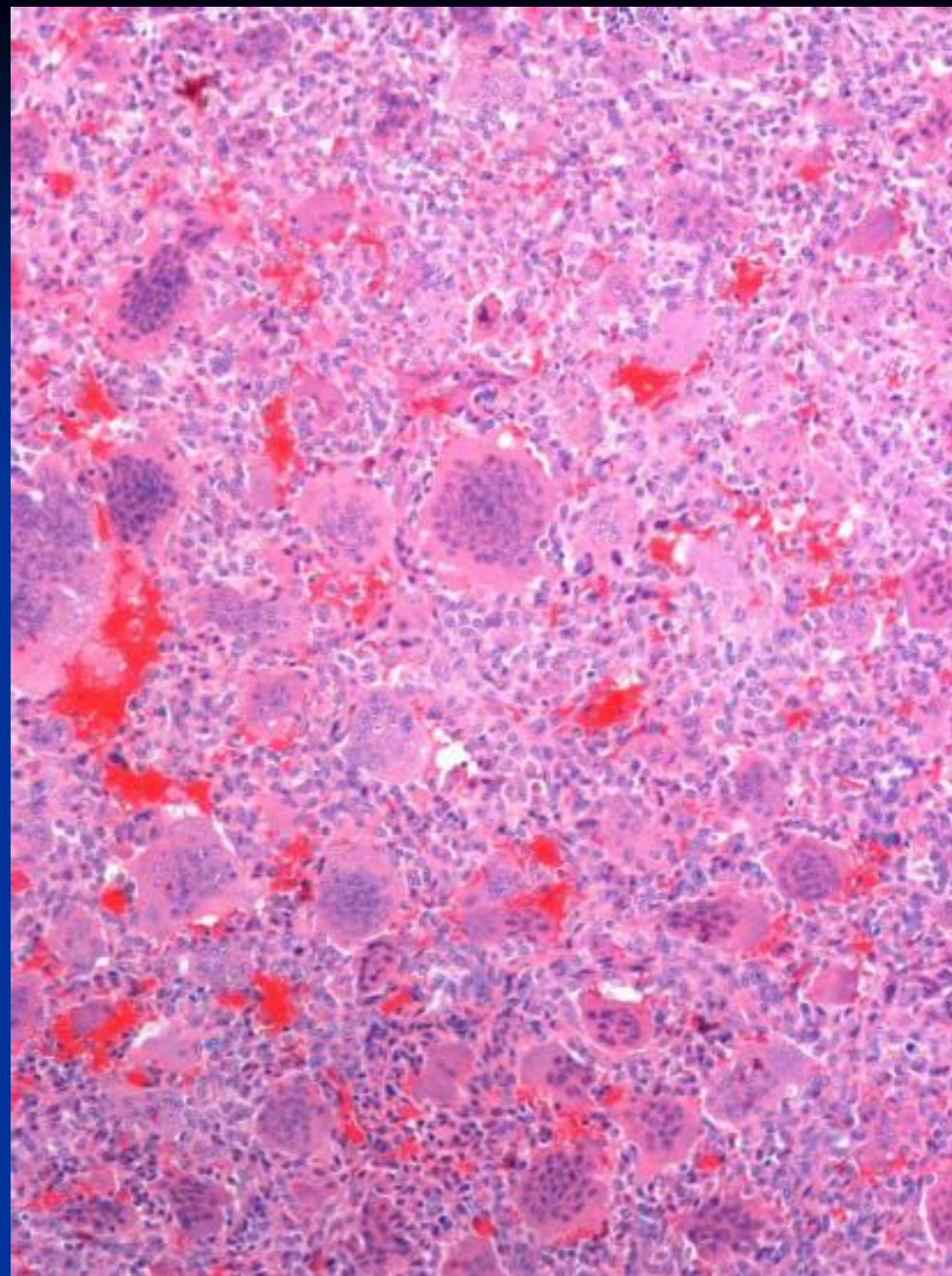

*Diagnosis Next

Wittig Orthopedic Oncology



Giant Cell Tumor

CASE #24

- 43 yo Male with L knee pain
- 2 weeks with dyspnea











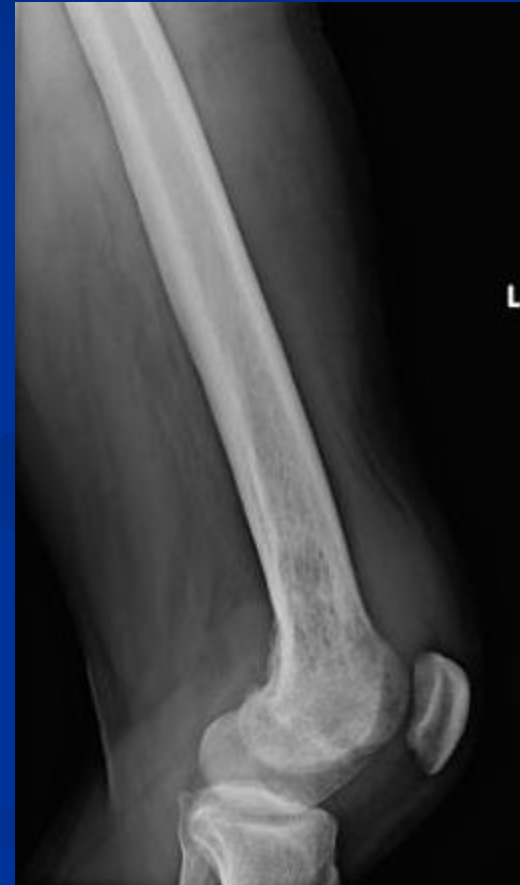

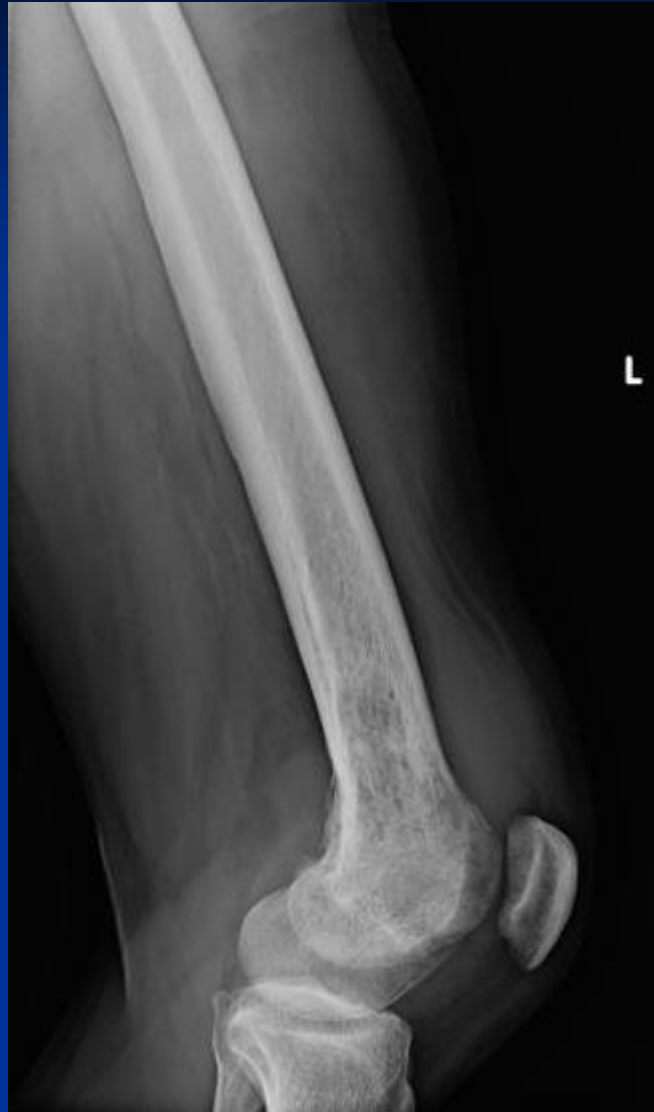

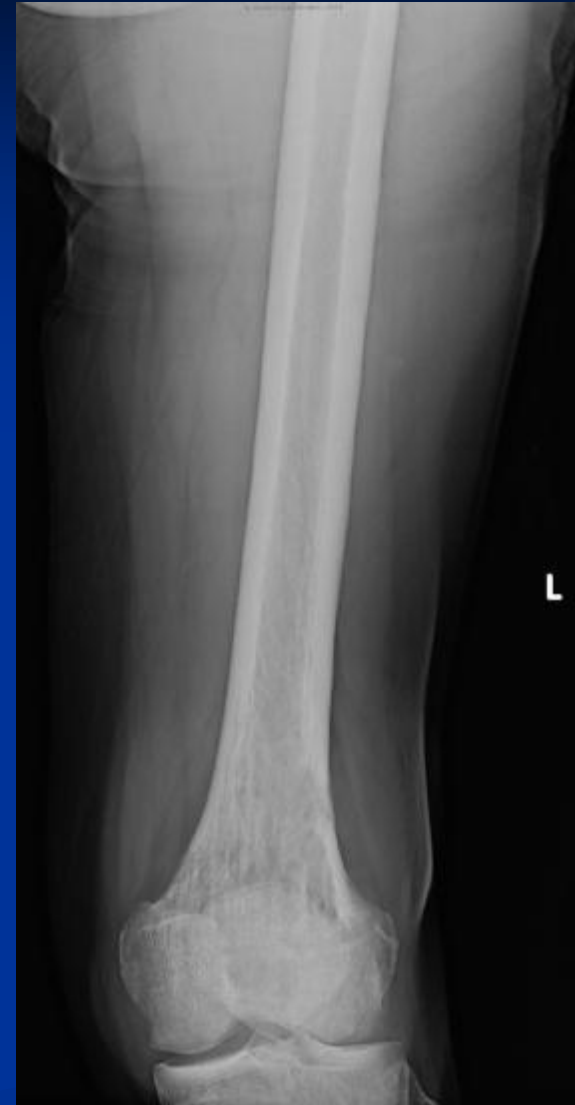



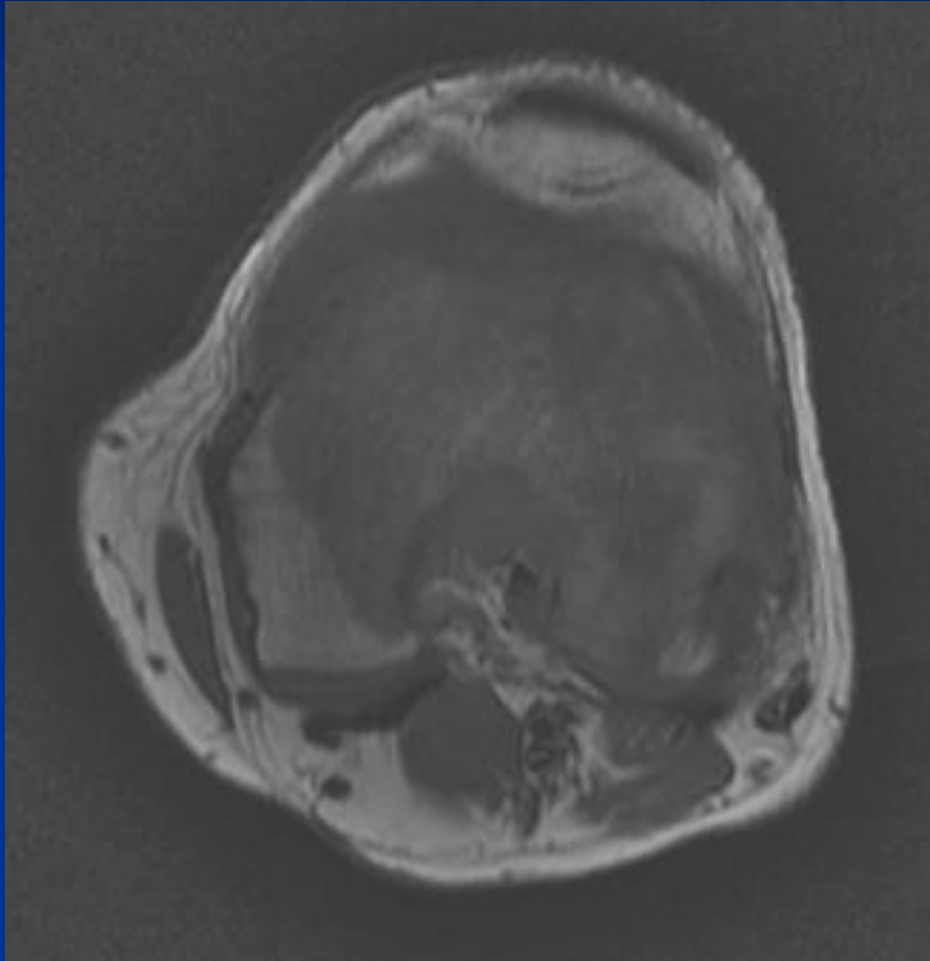

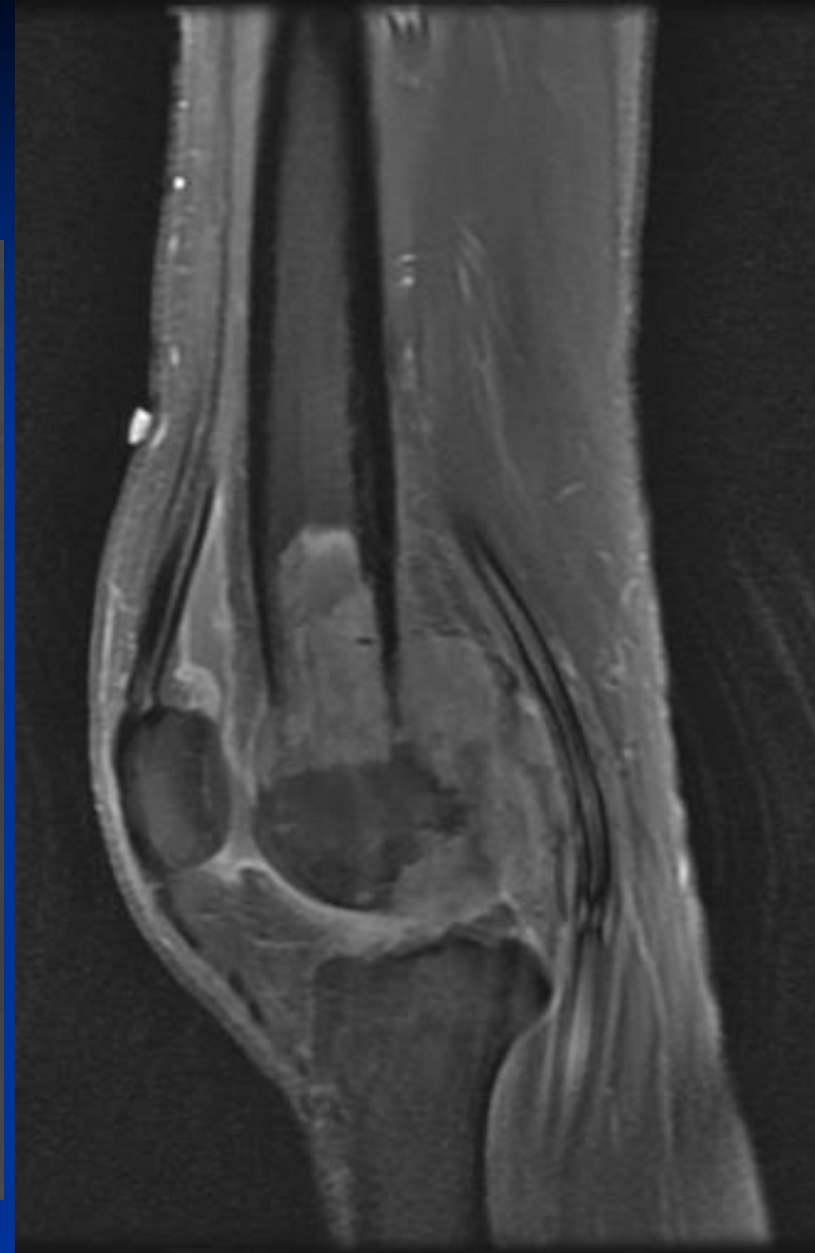



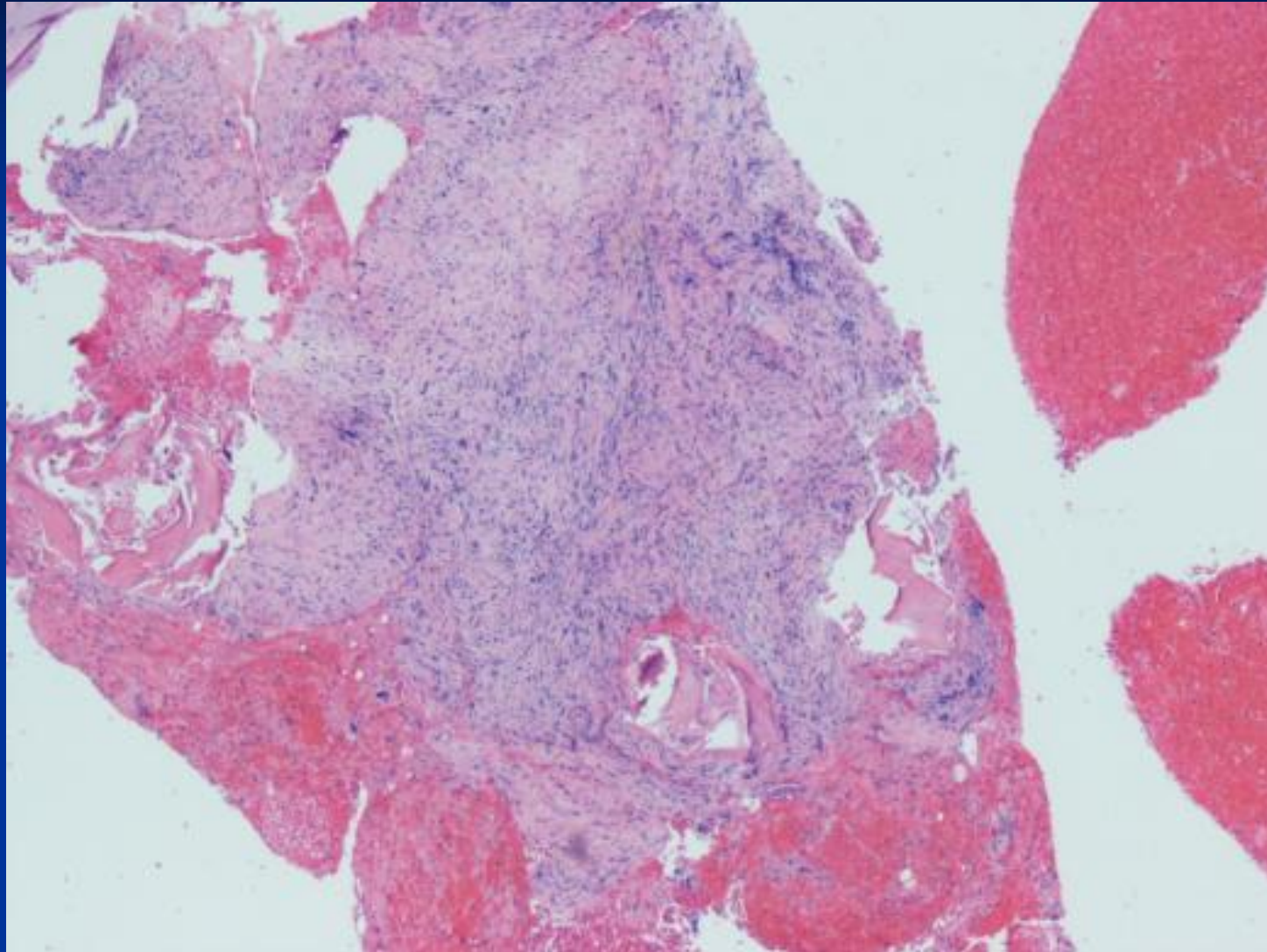

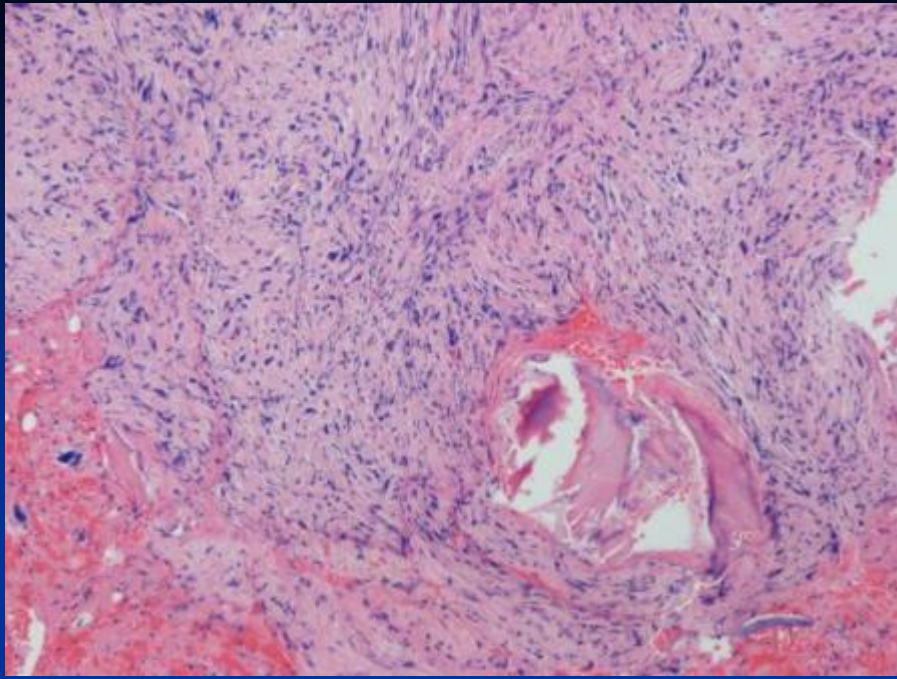

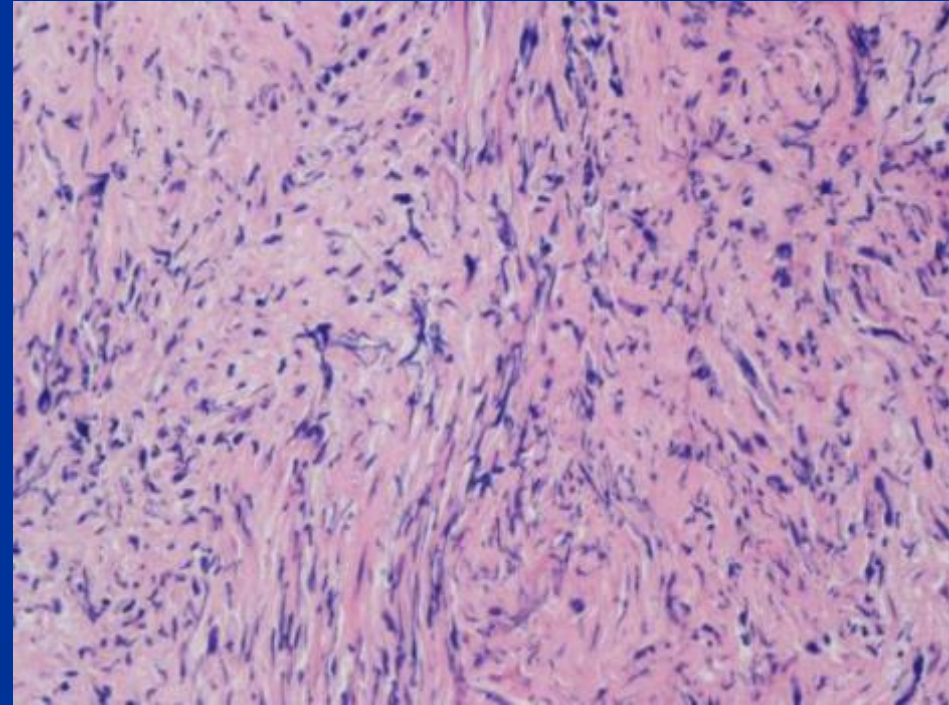

***Diagnosis Next**





Undifferentiated pleomorphic sarcoma of bone (MFH)

CASE #25

- 8 yo boy
- Pain in the left distal tibia for 4 weeks

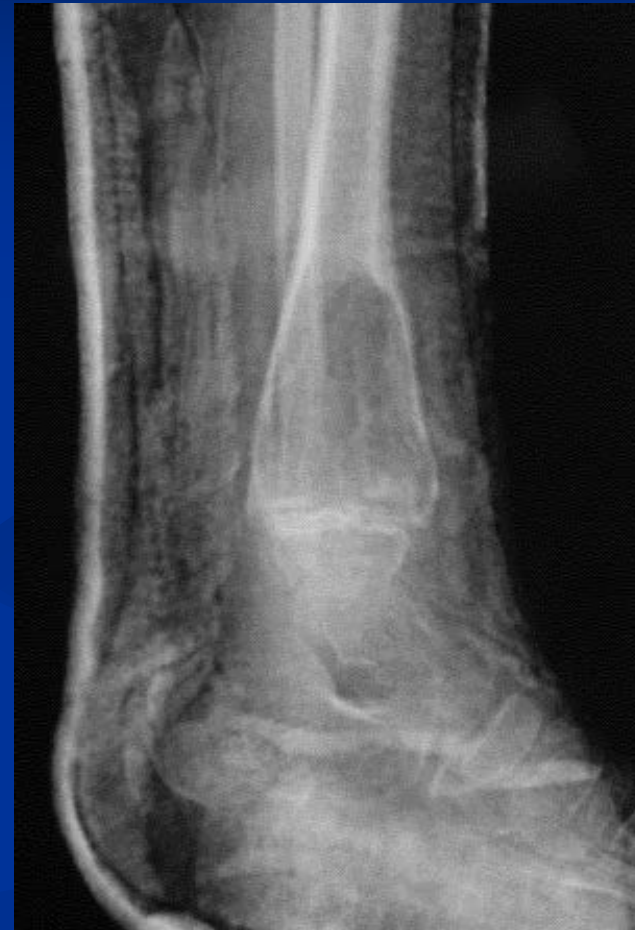



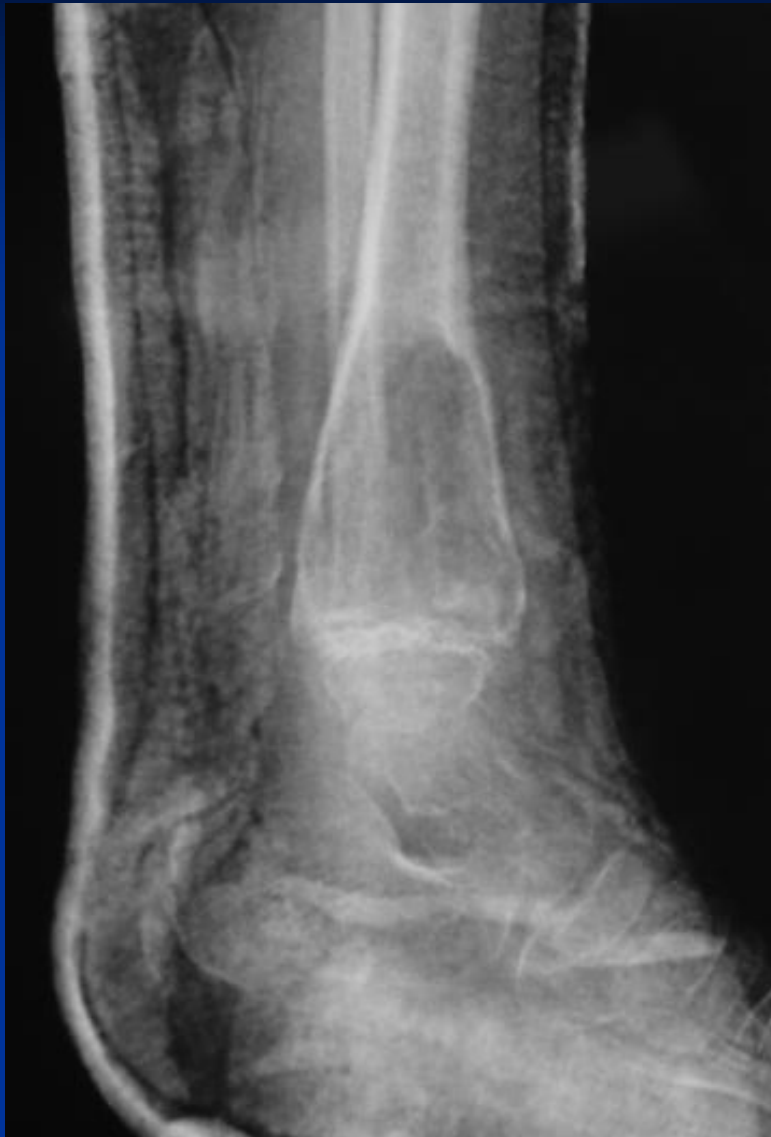

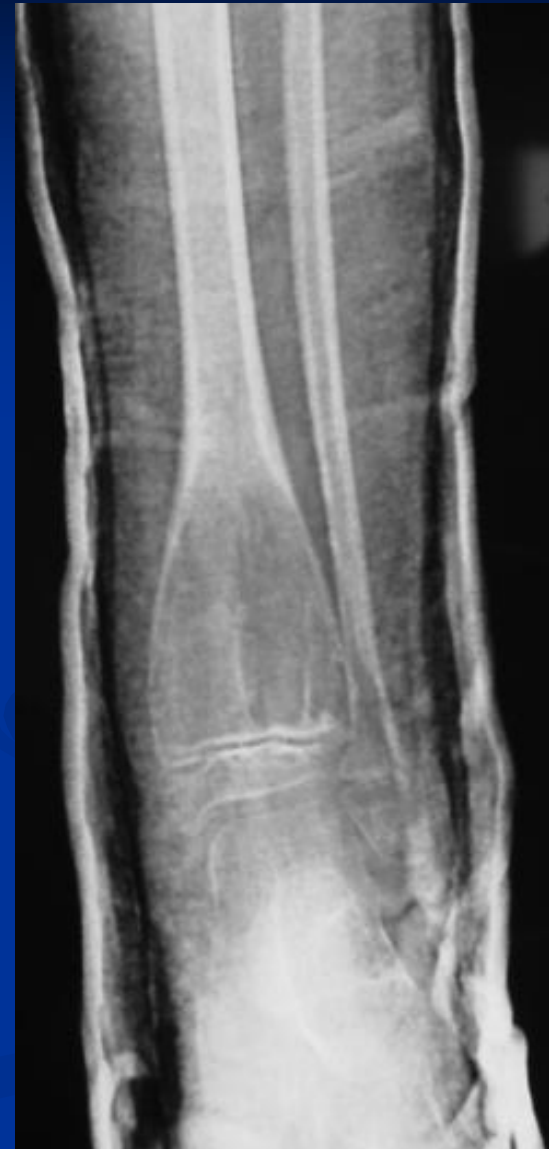



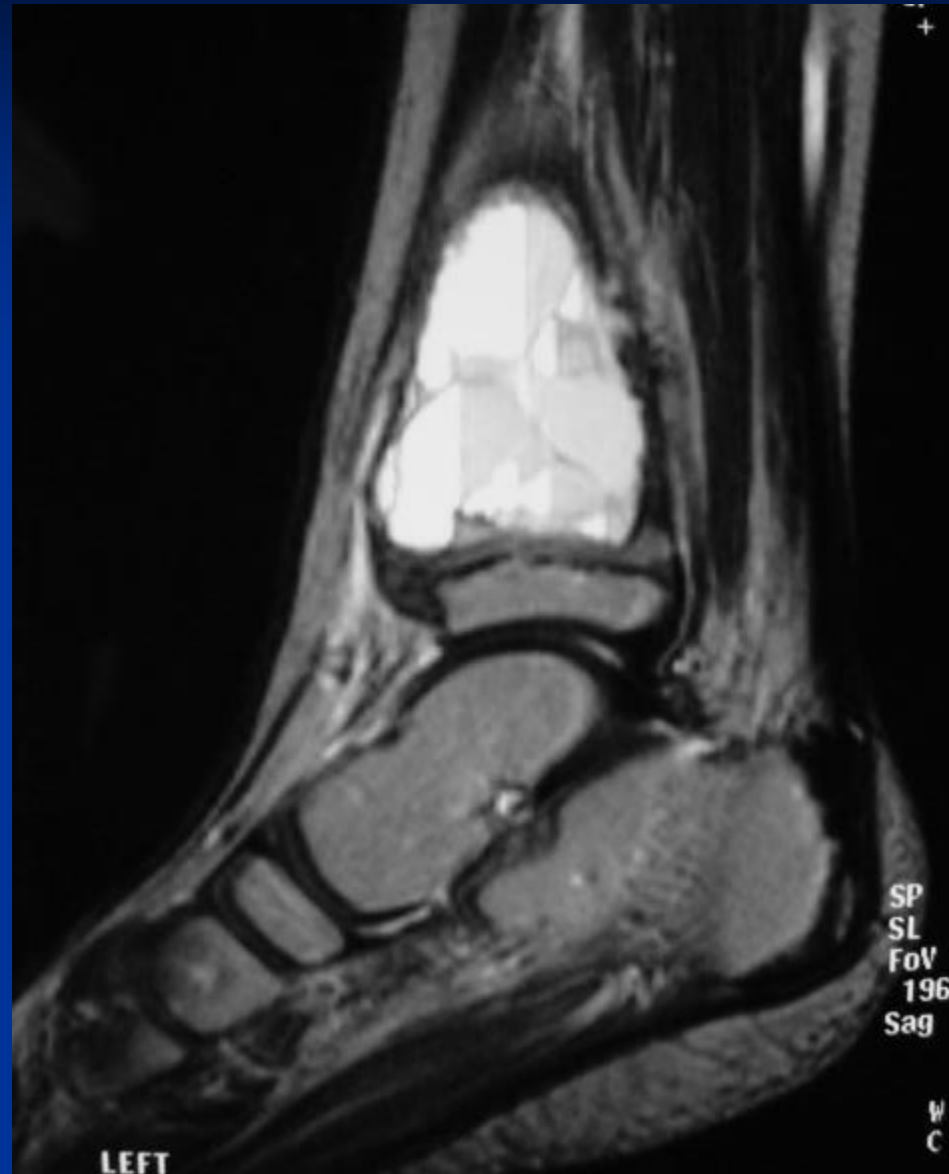

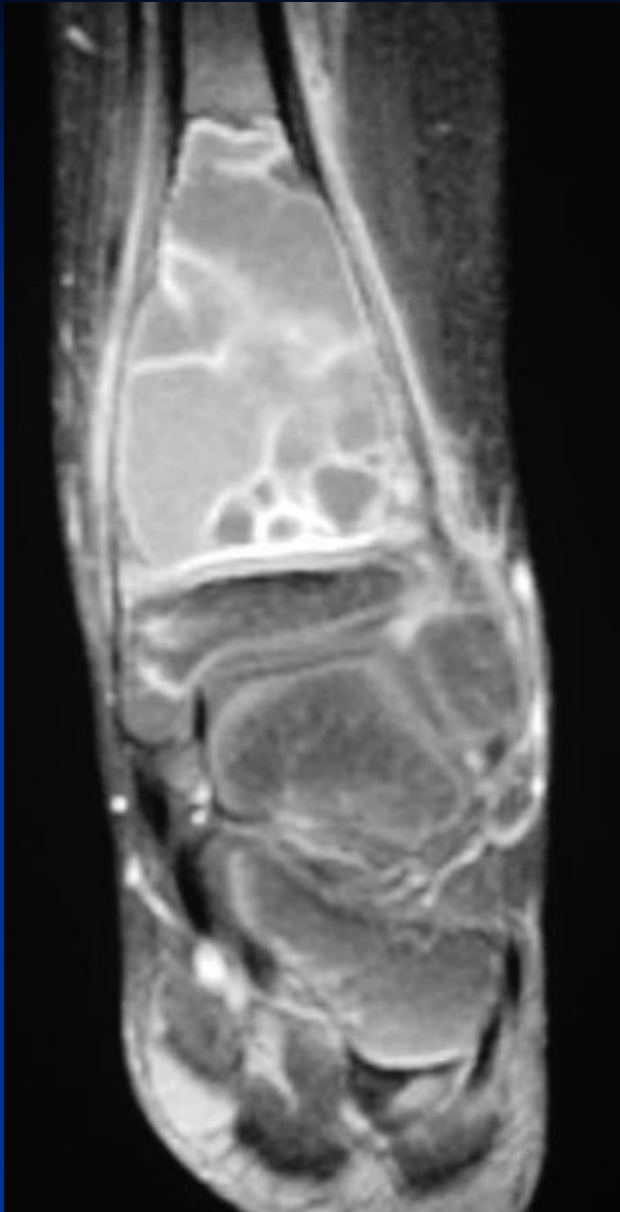

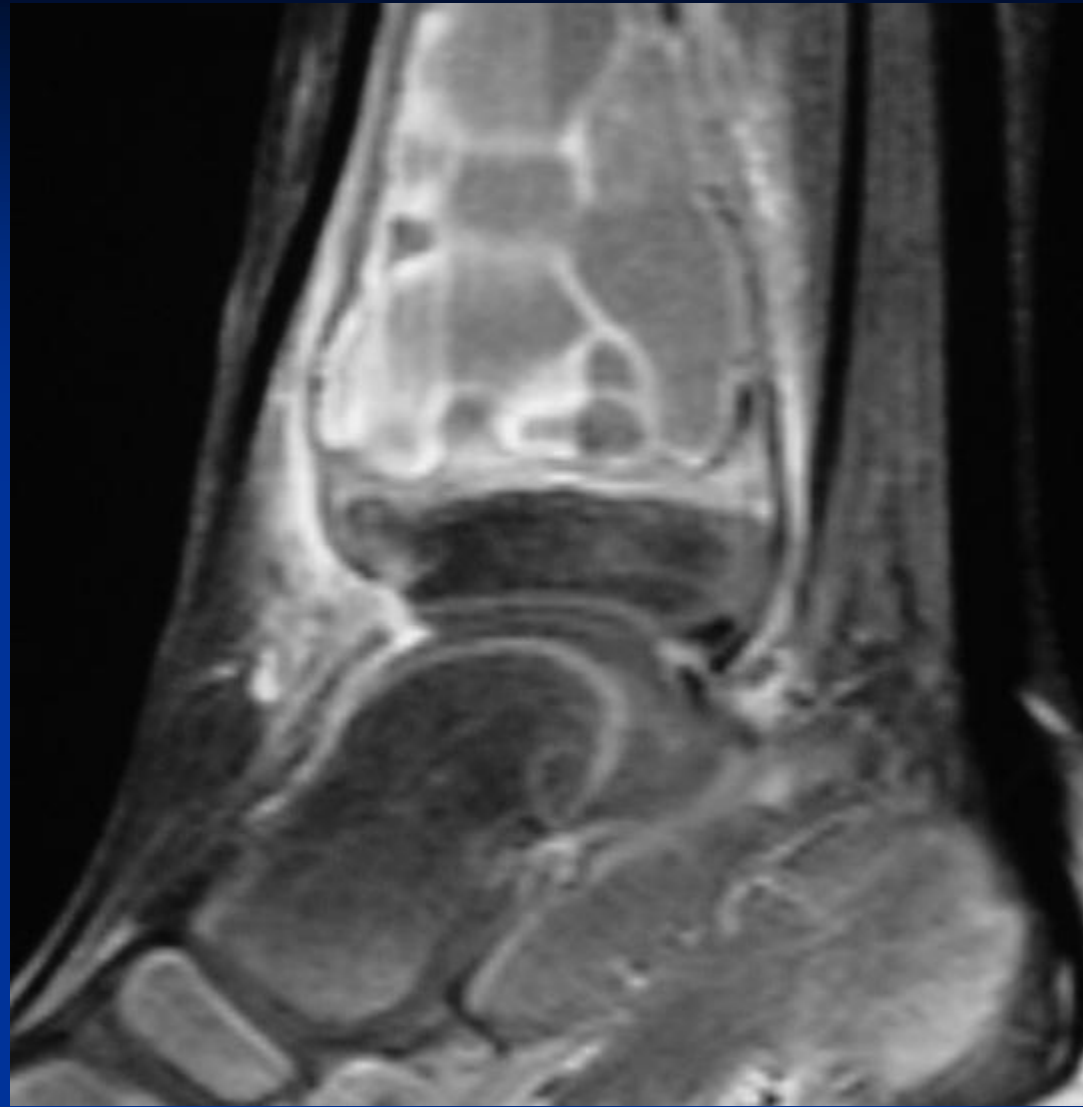

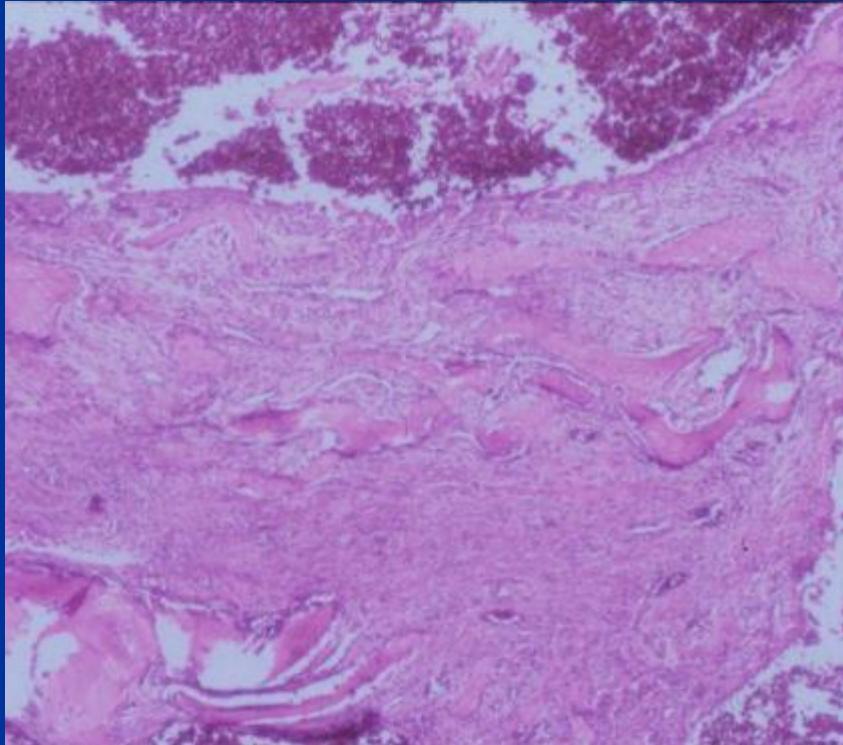

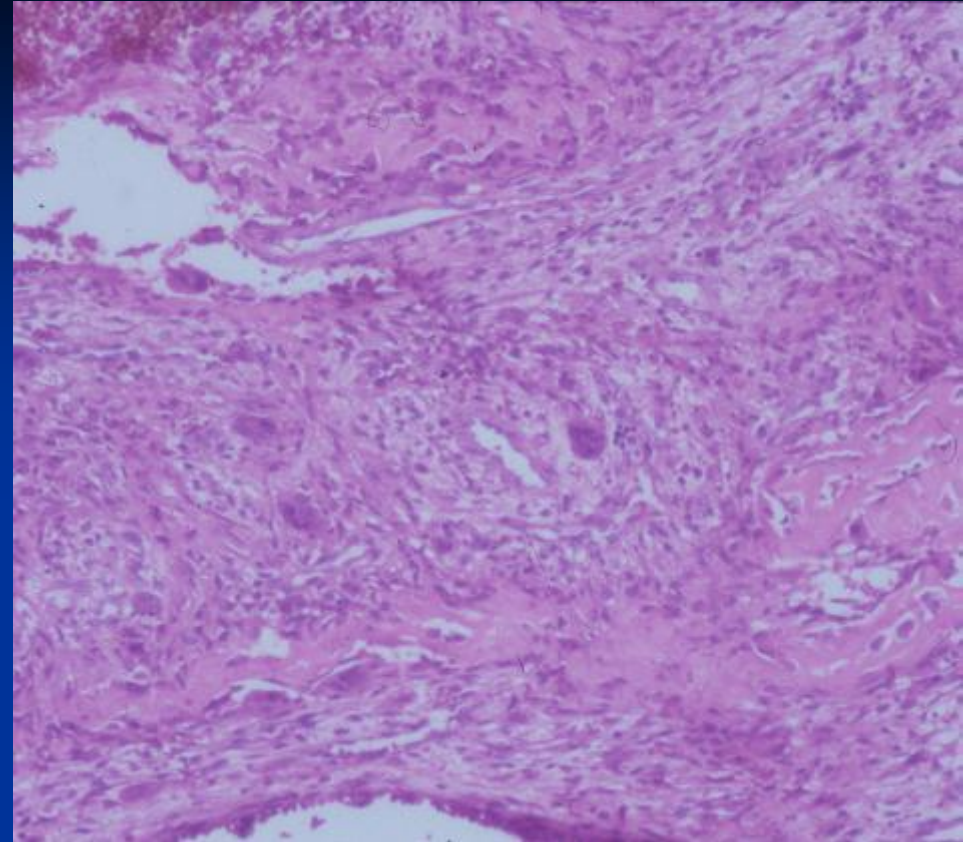

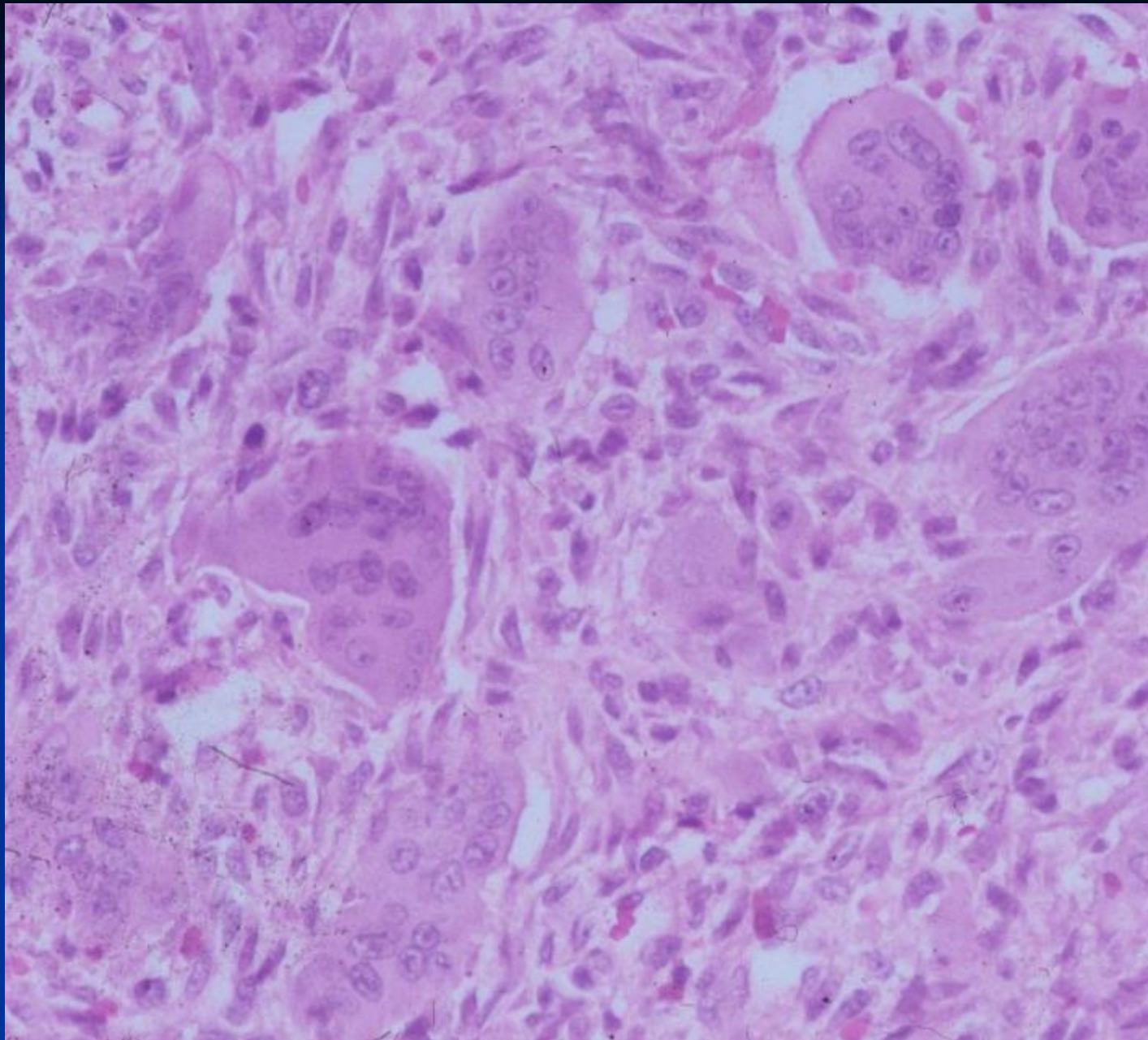

*Diagnosis Next

Wittig Orthopedic Oncology



Aneurysmal Bone Cyst





CASE #26

- 8 yo boy
- Pain in the left knee with exercise











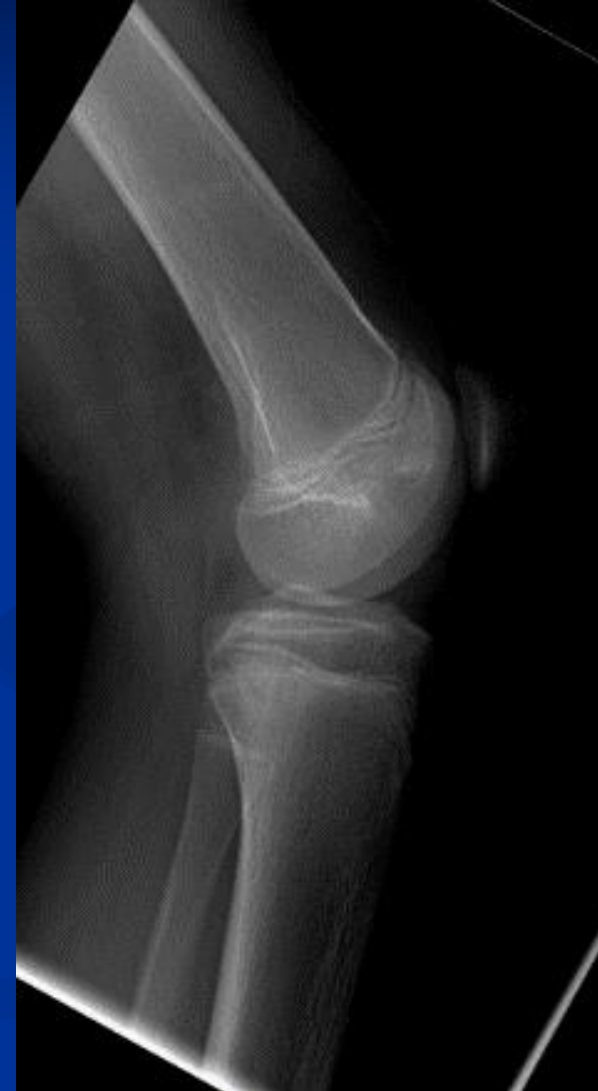



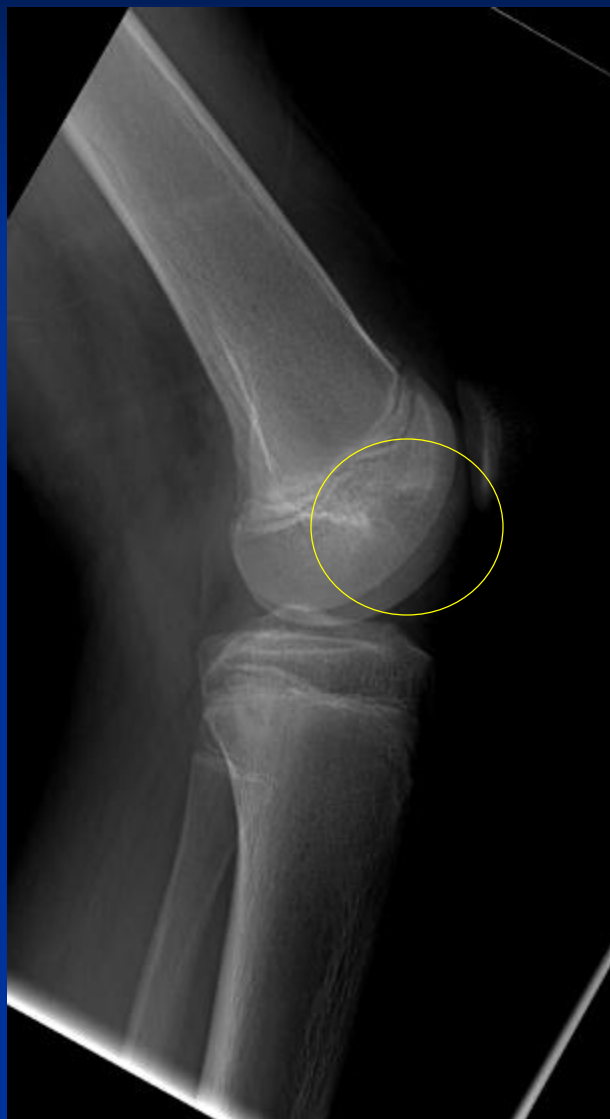

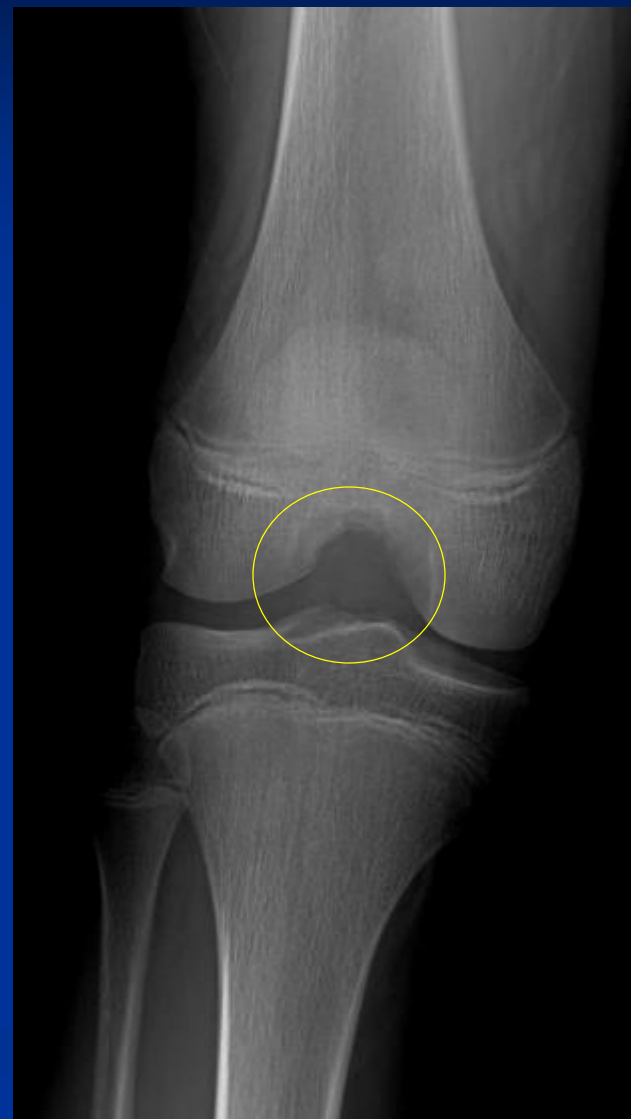

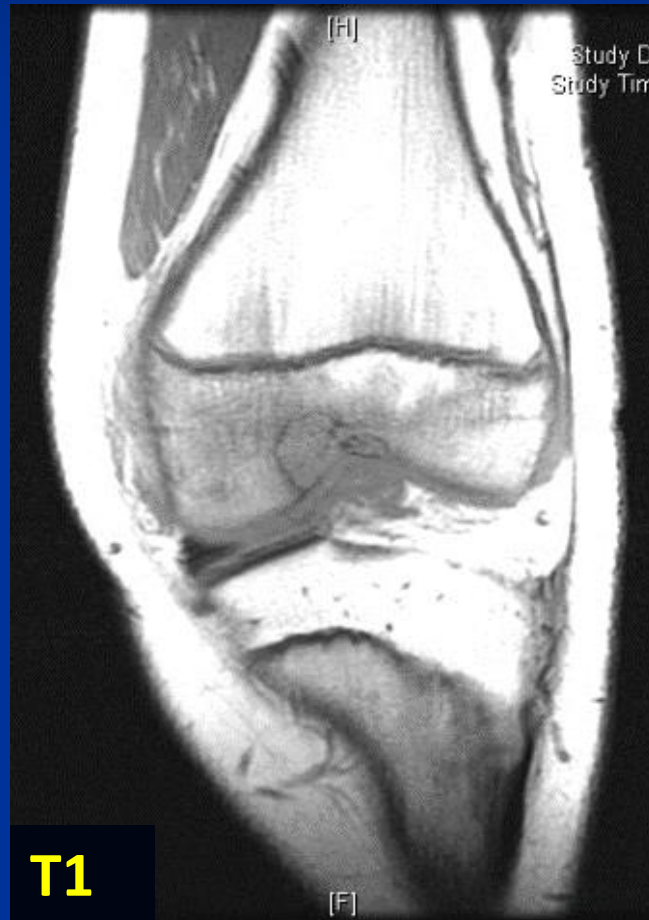

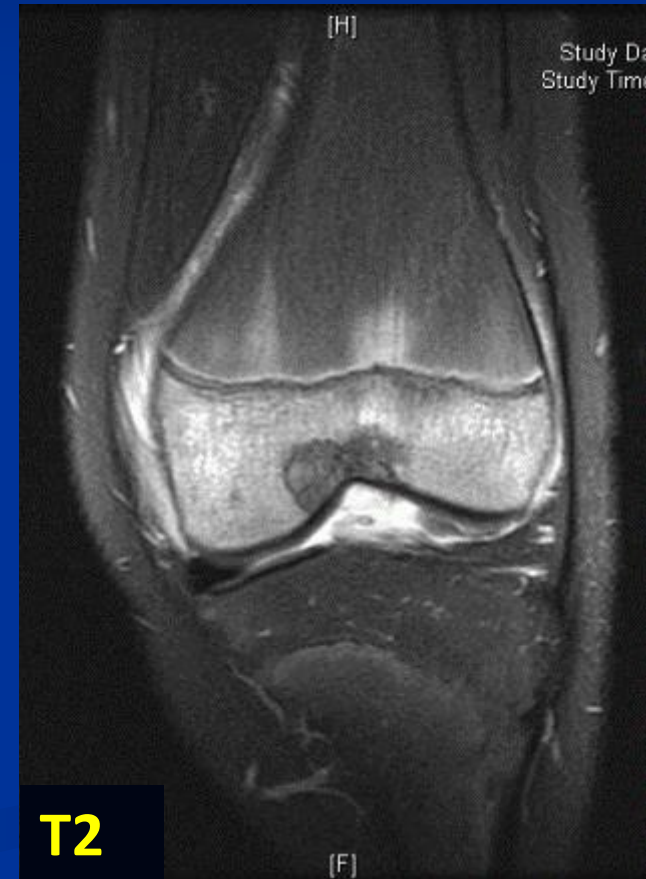



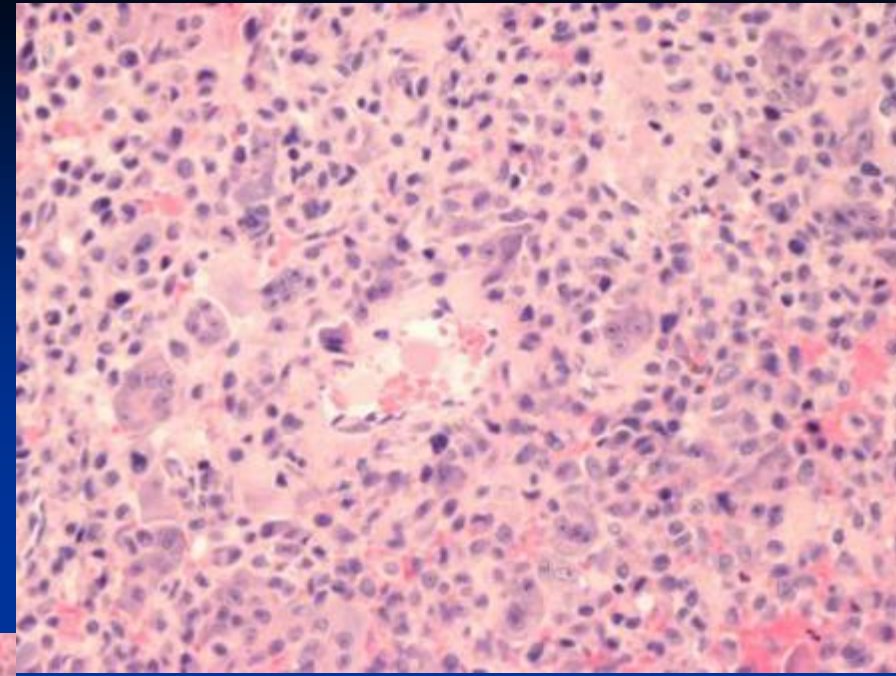

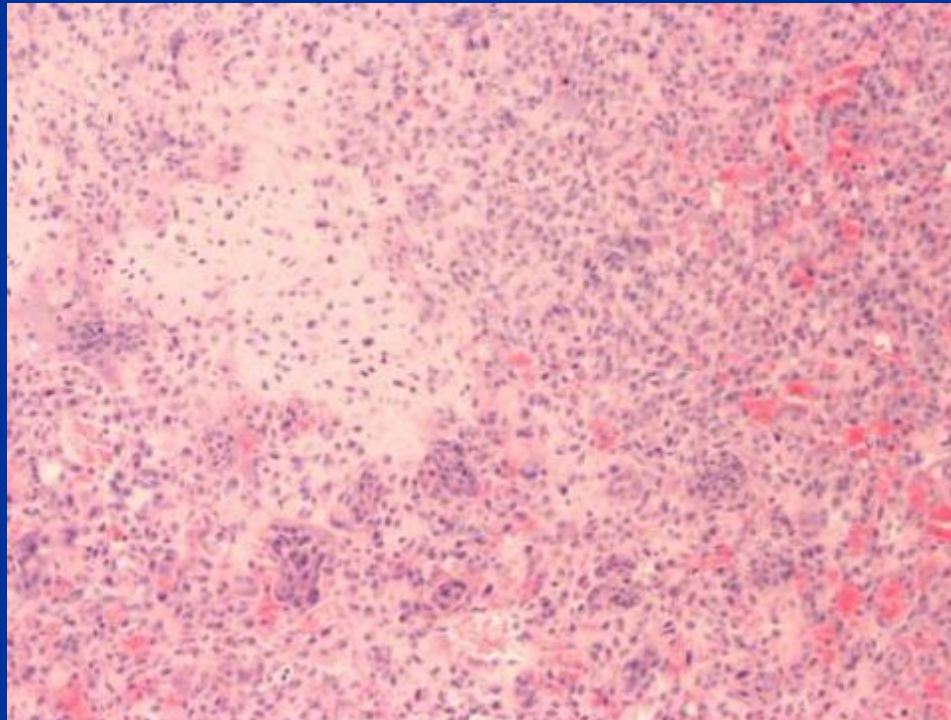

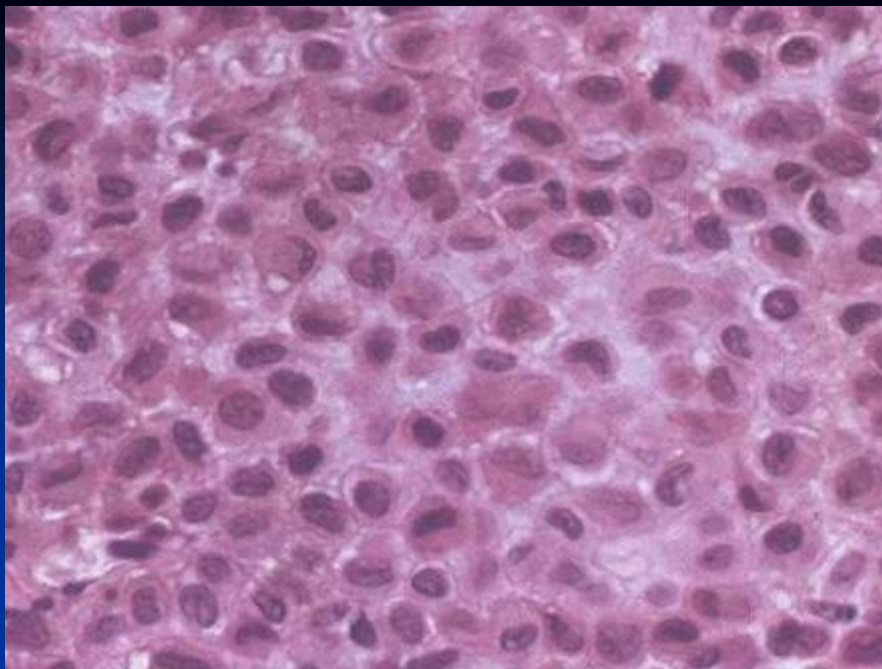

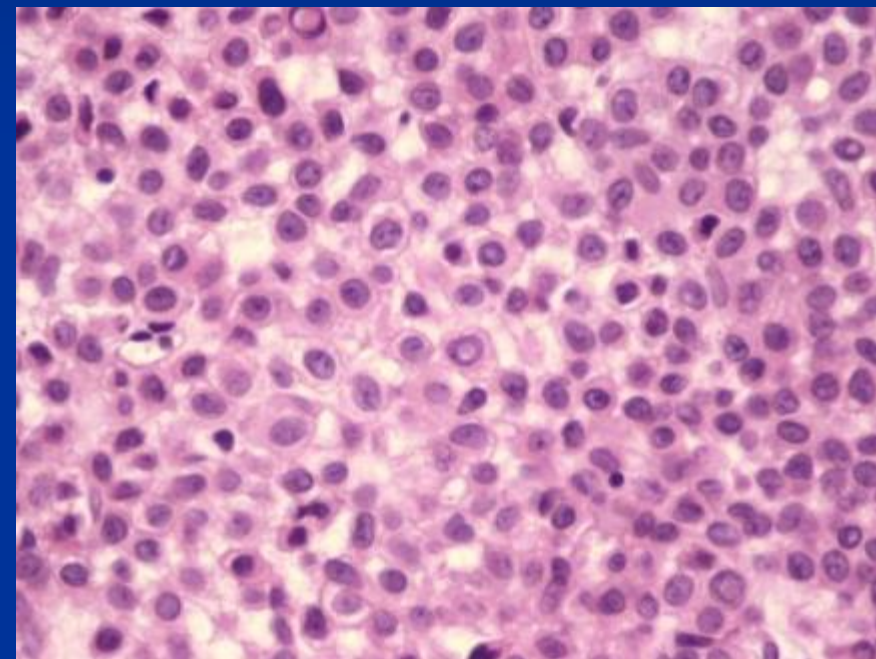

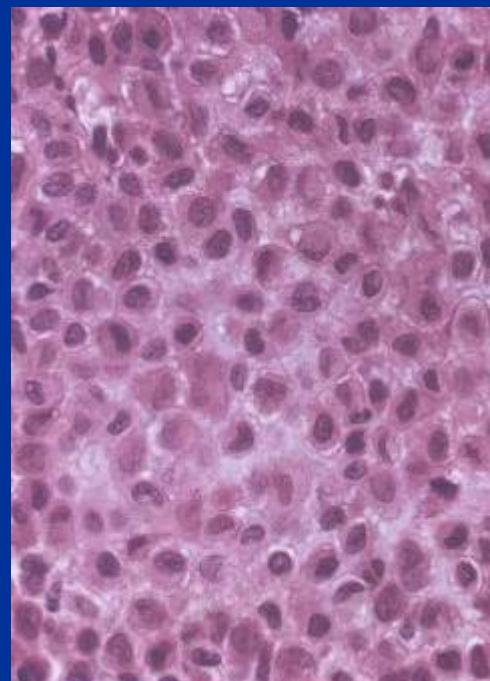

***Diagnosis Next**



Chondroblastoma



CASE #27

- 5 yo boy
- Redness, swelling in the right thigh.
- Fever for the last week.

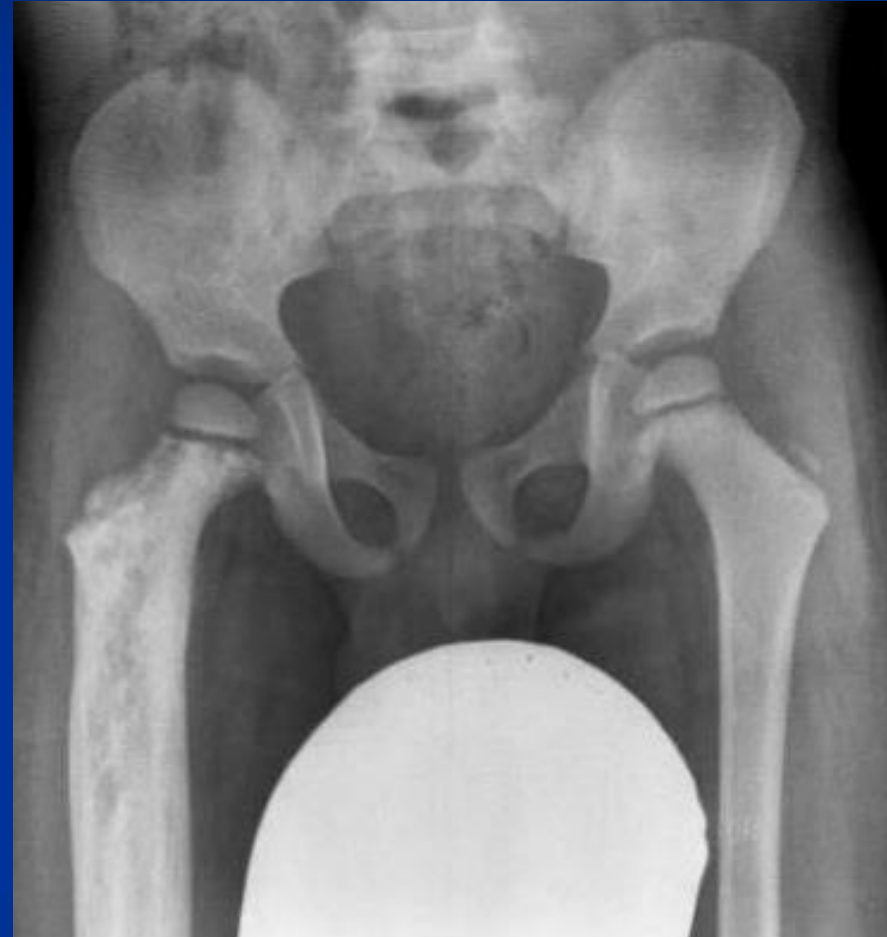

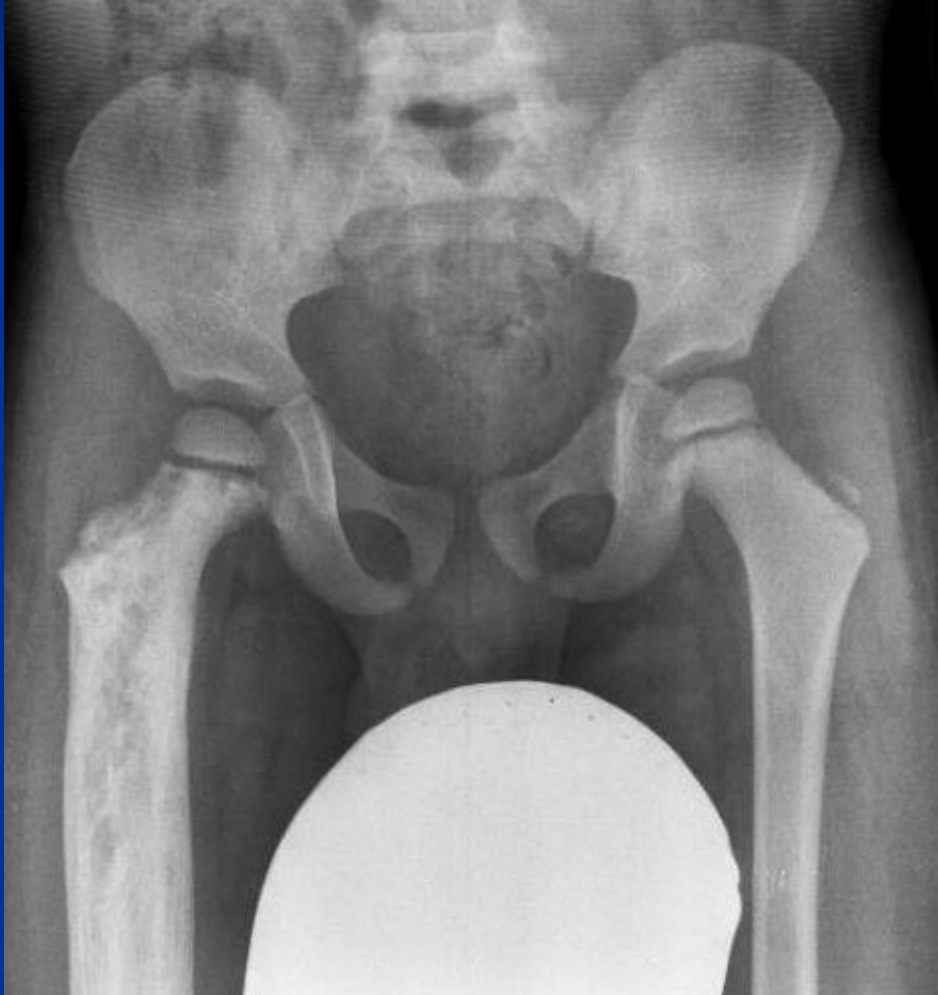

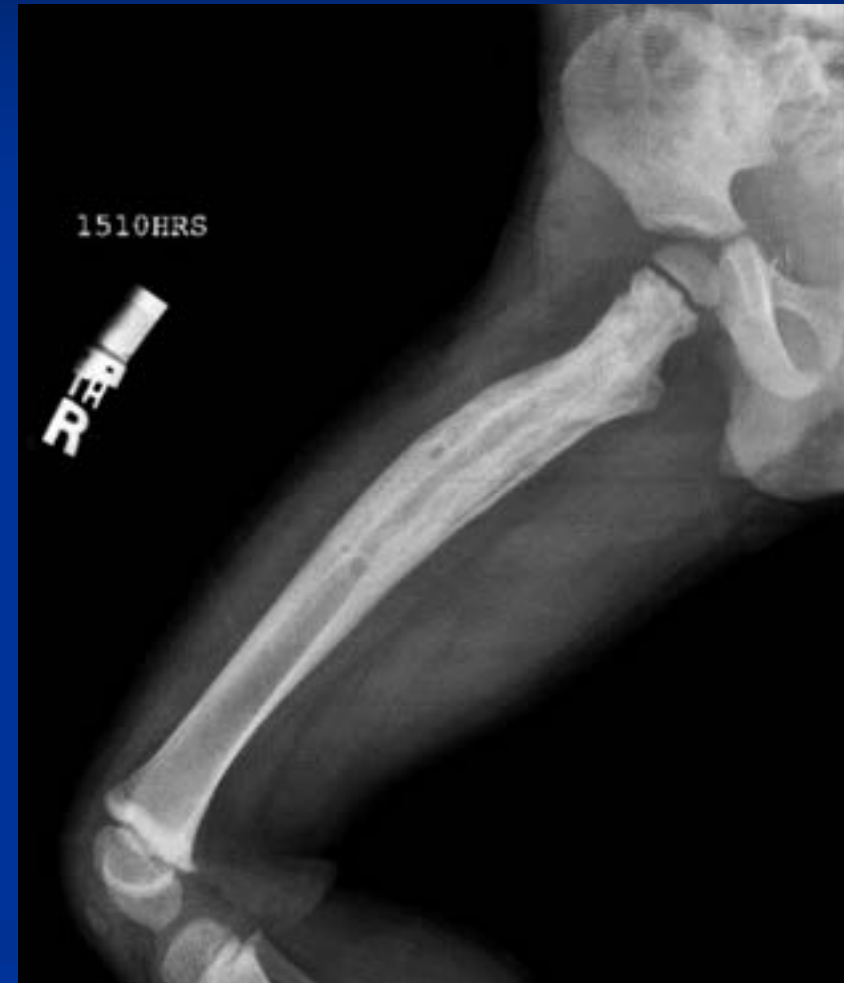

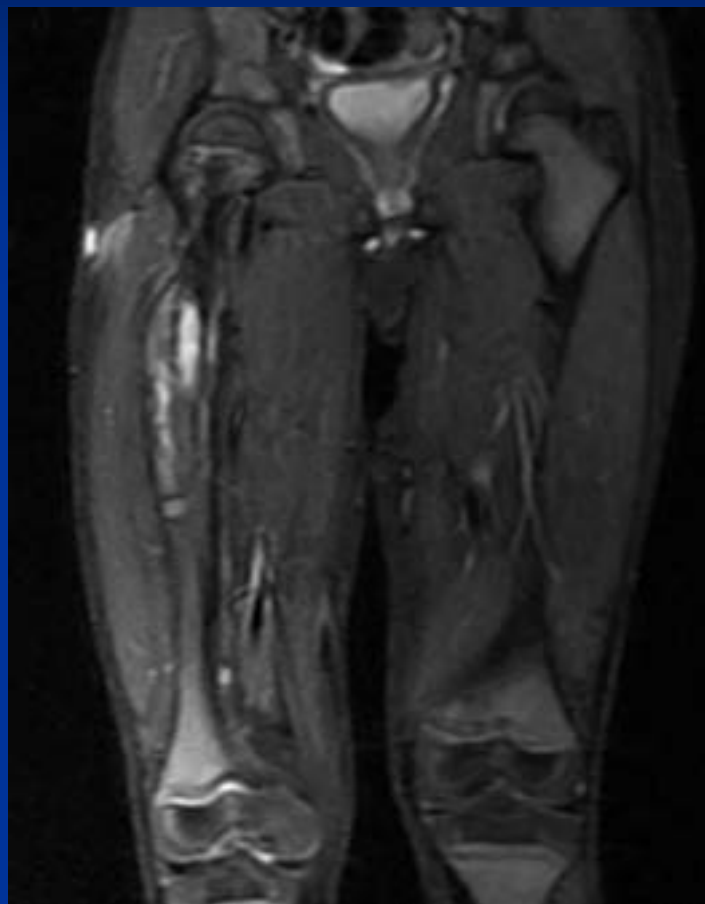

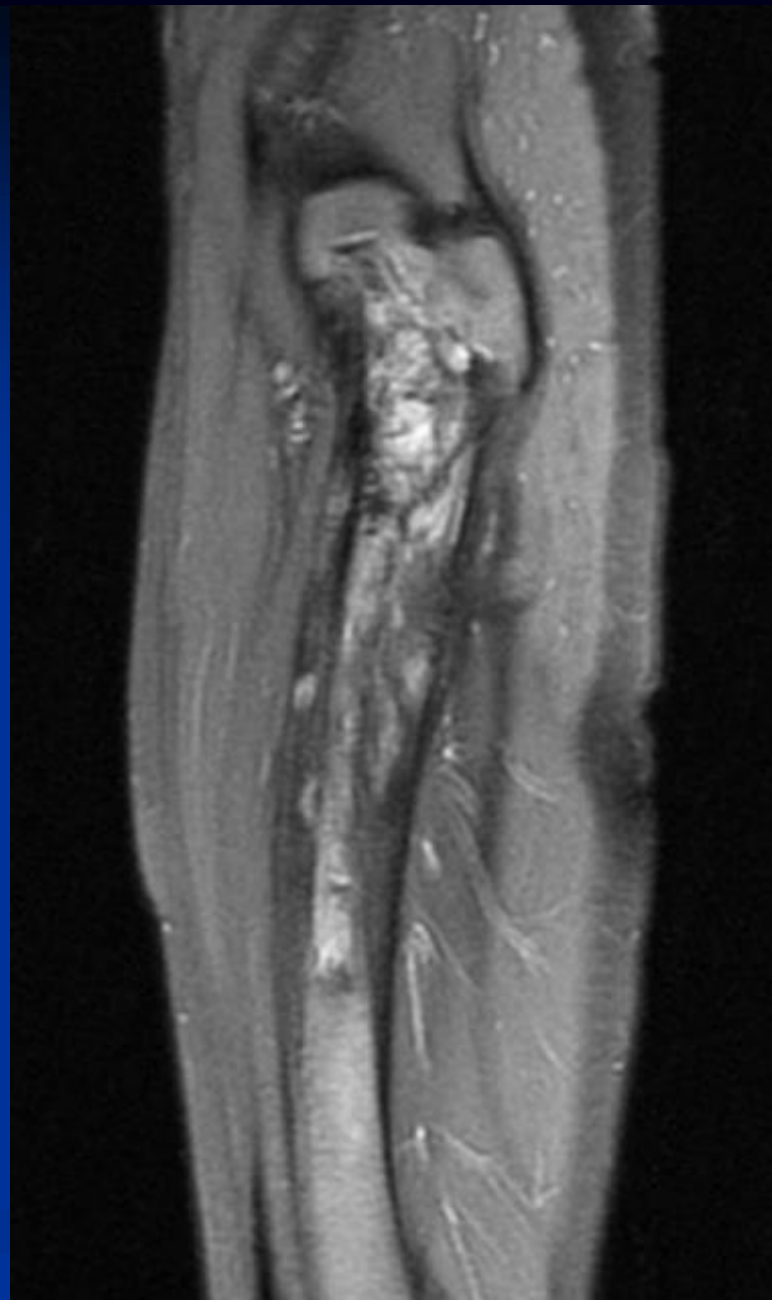

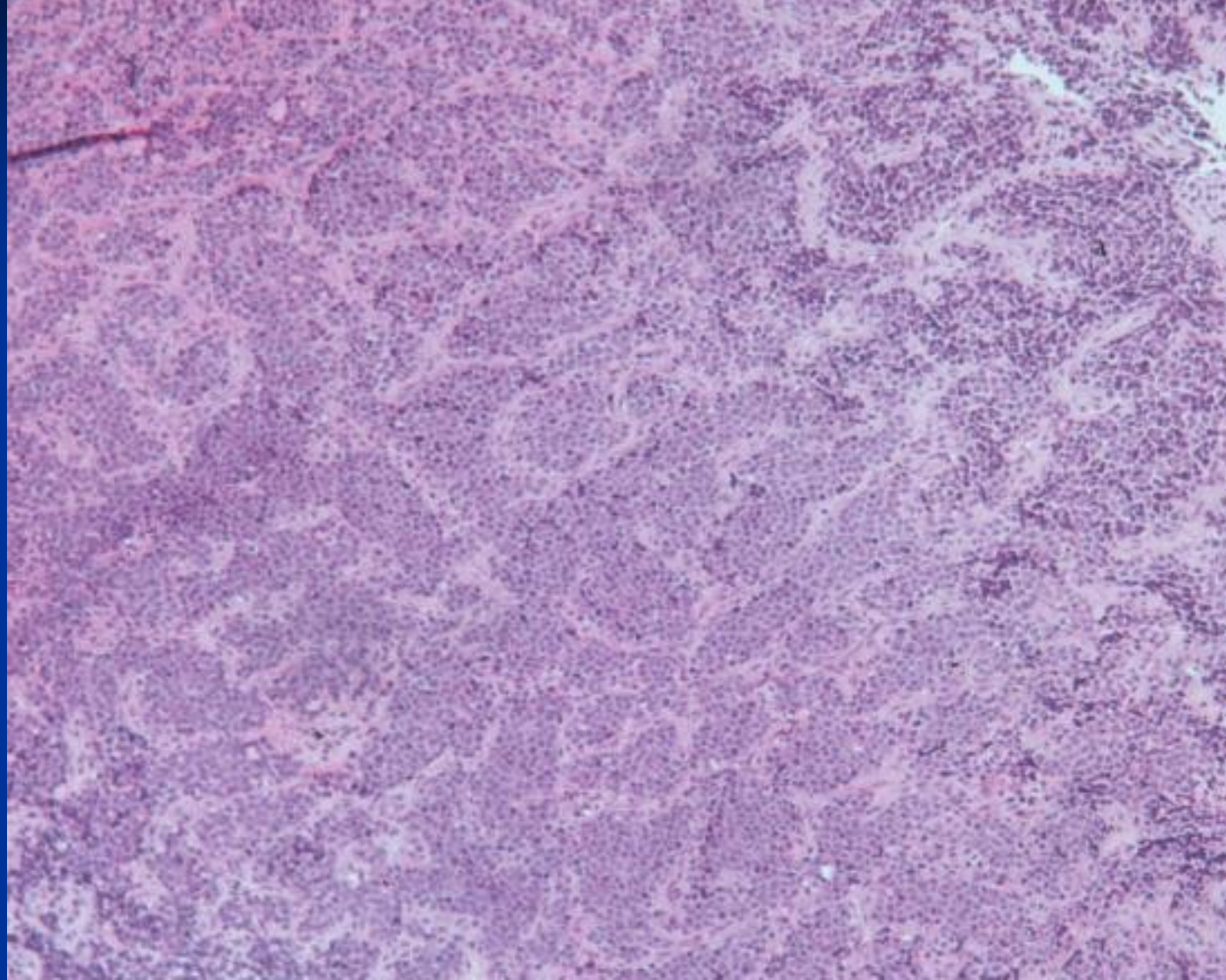

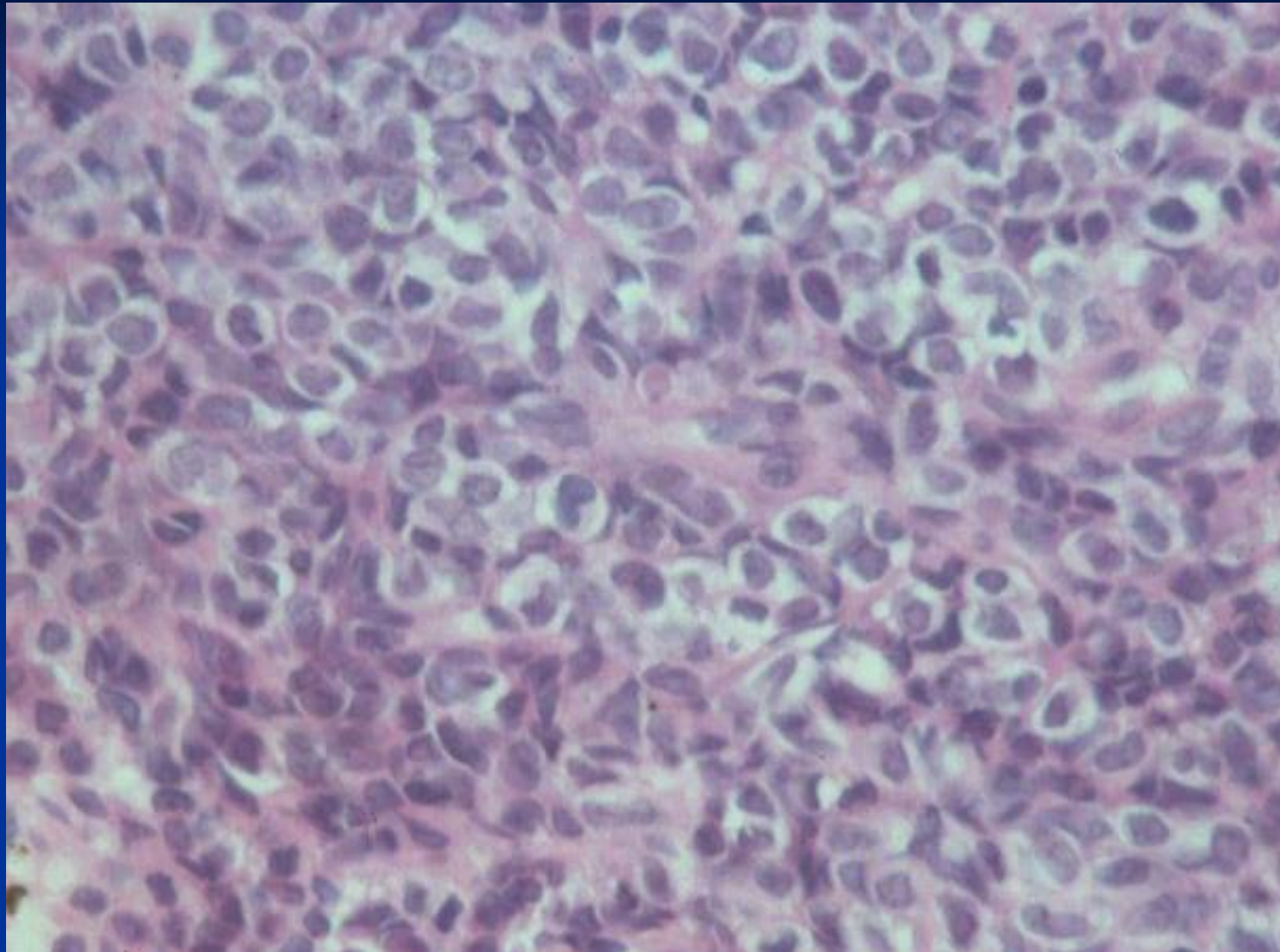



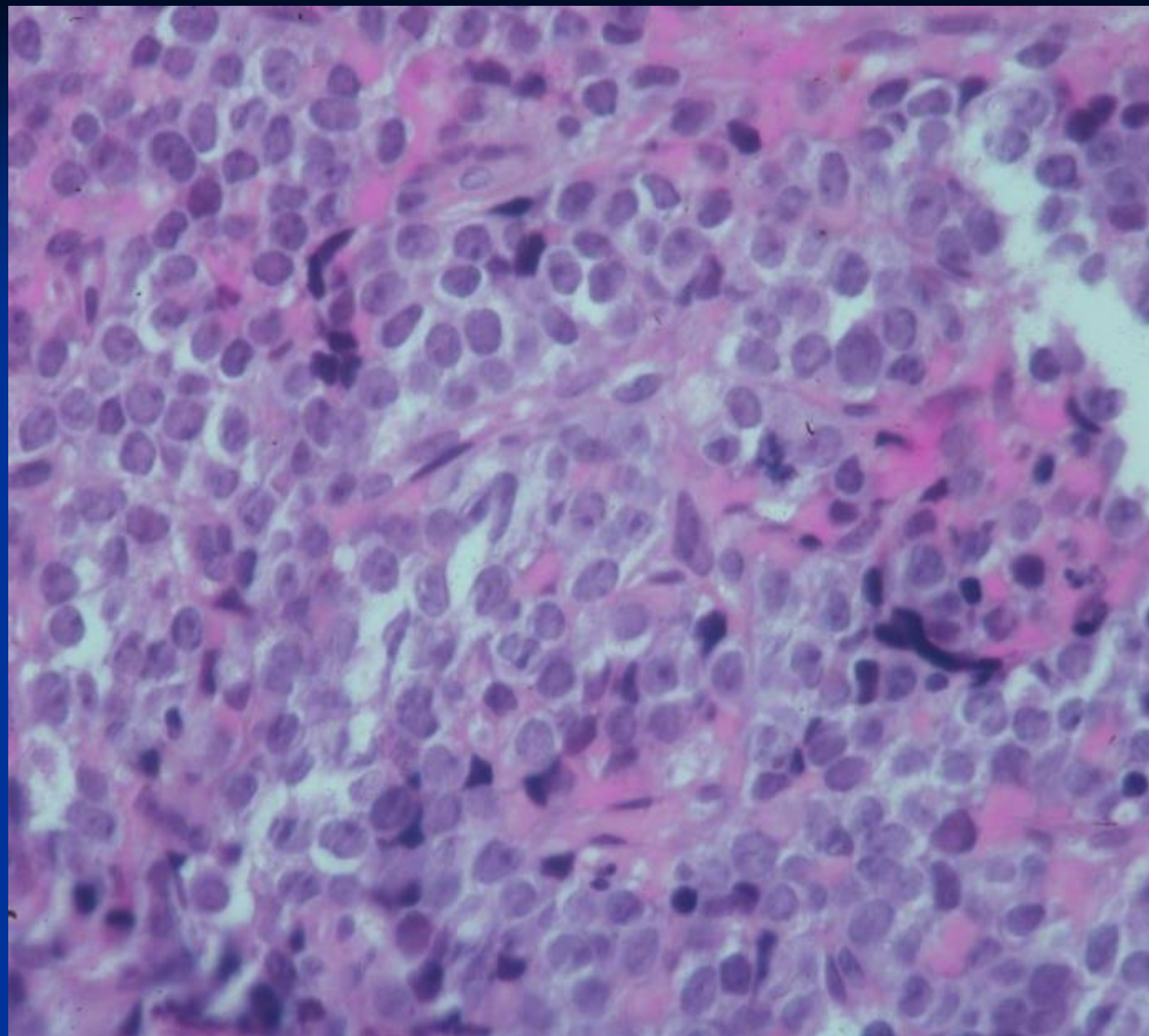

*Diagnosis Next

Wittig Orthopedic Oncology



Ewing Sarcoma



CASE #28

- 75 yo male
- Progressive left hip pain

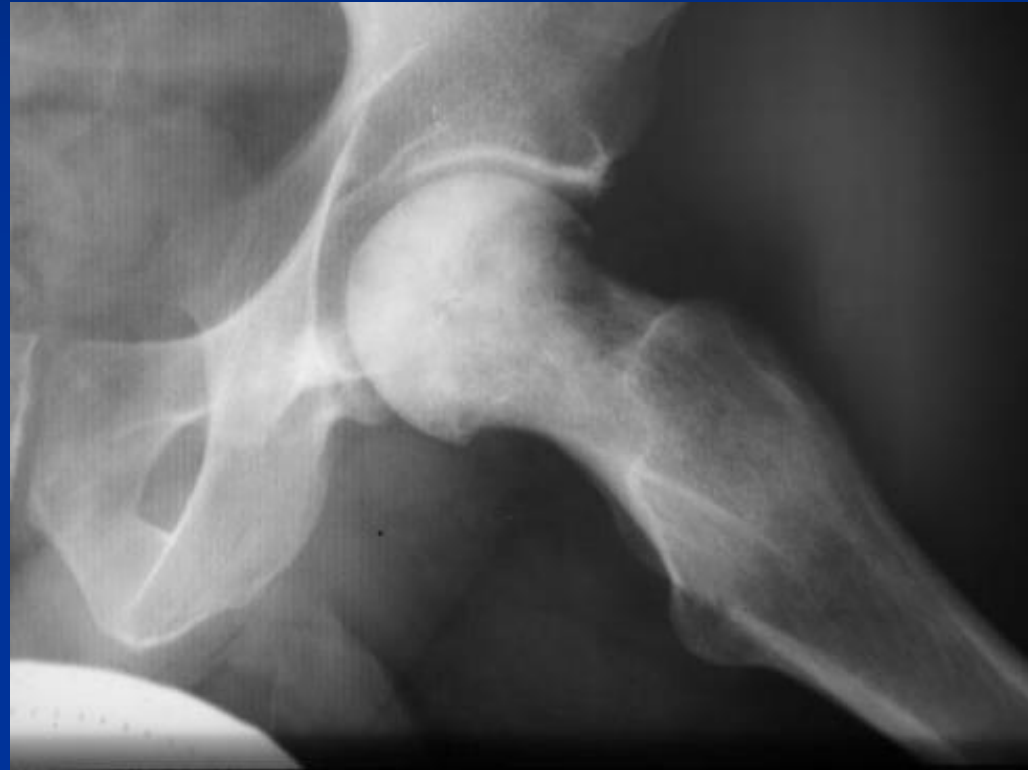

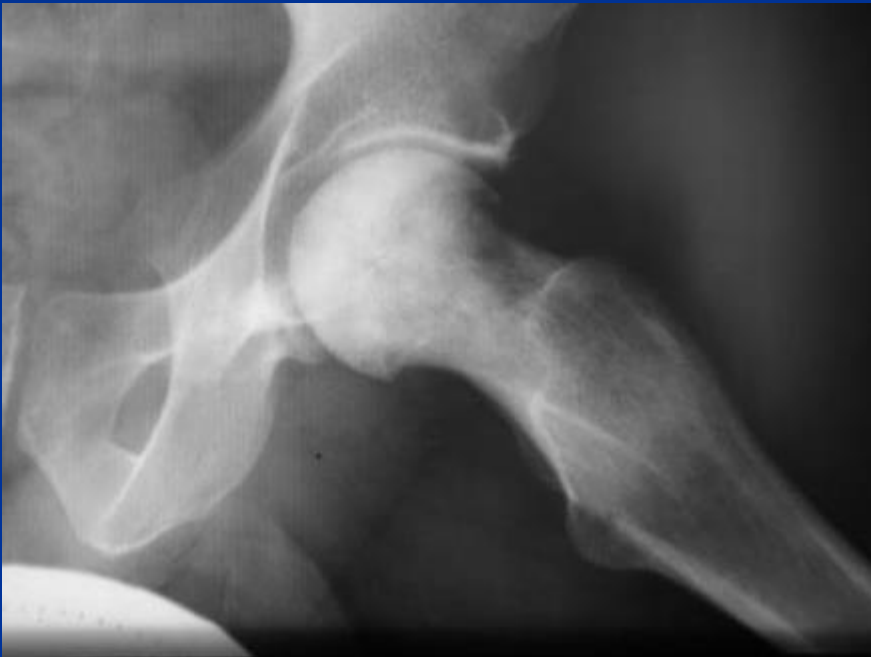

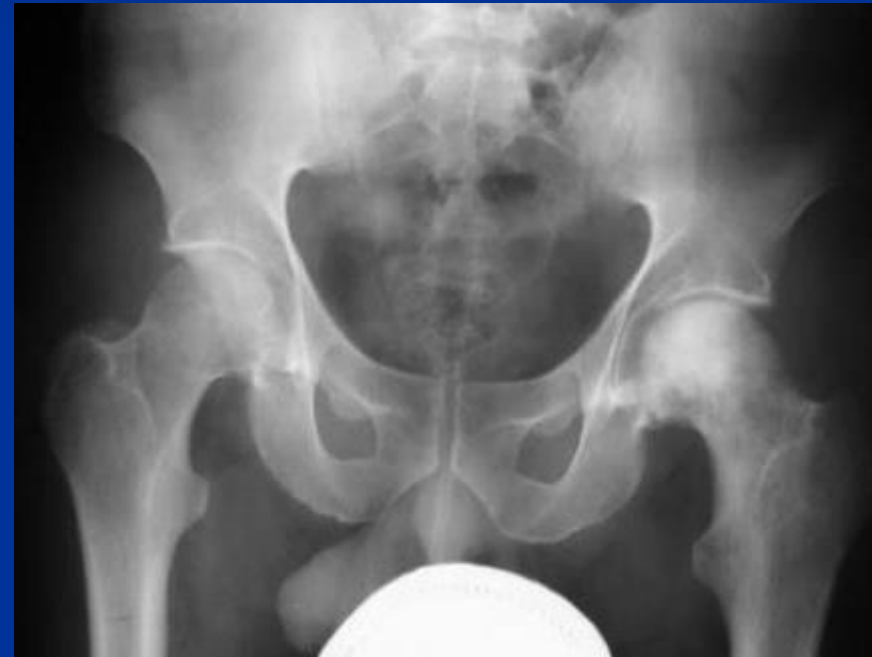



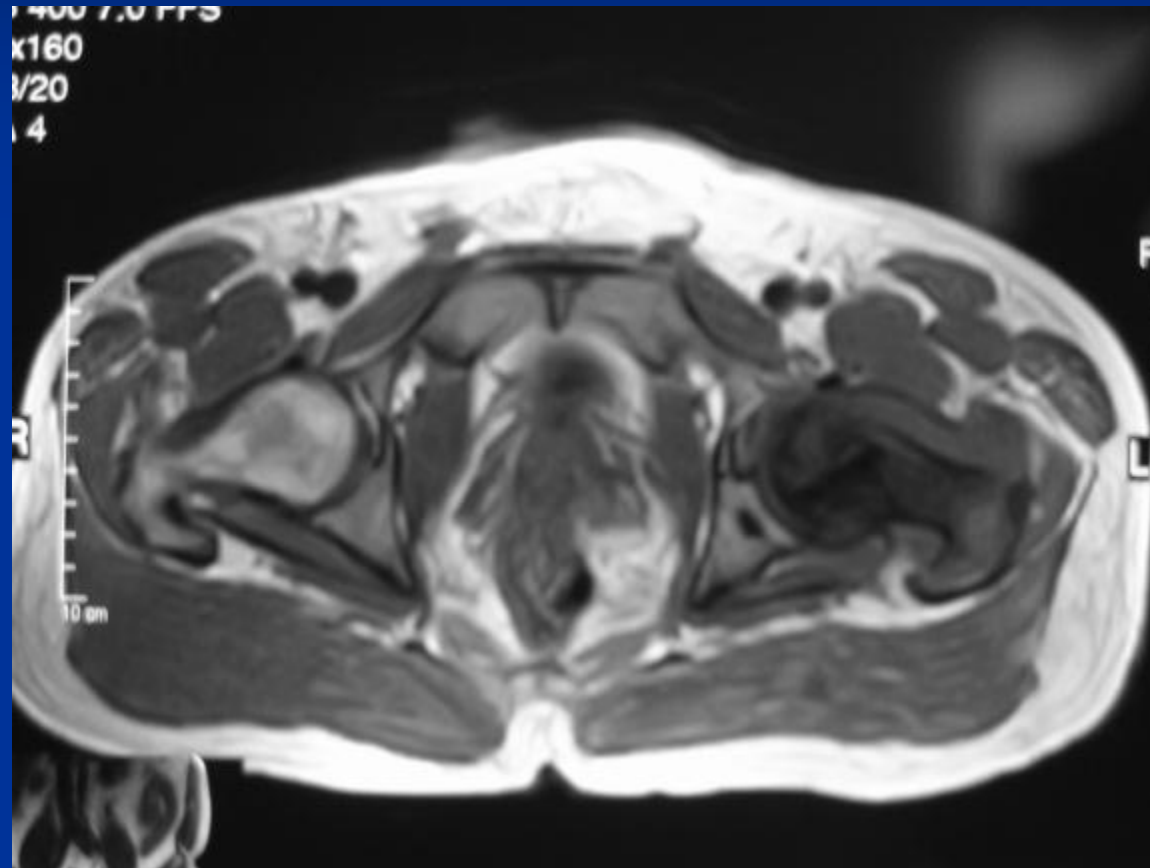



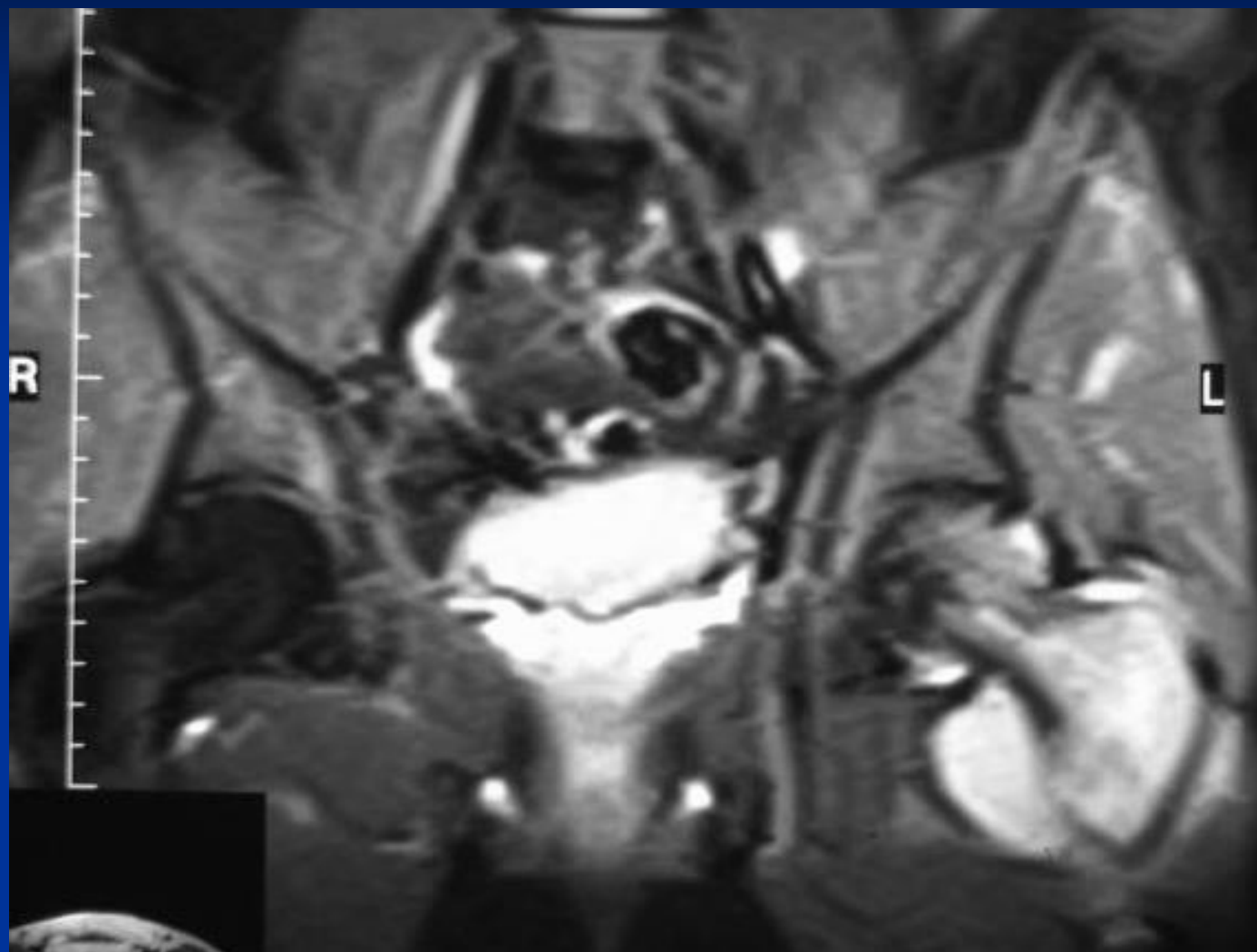

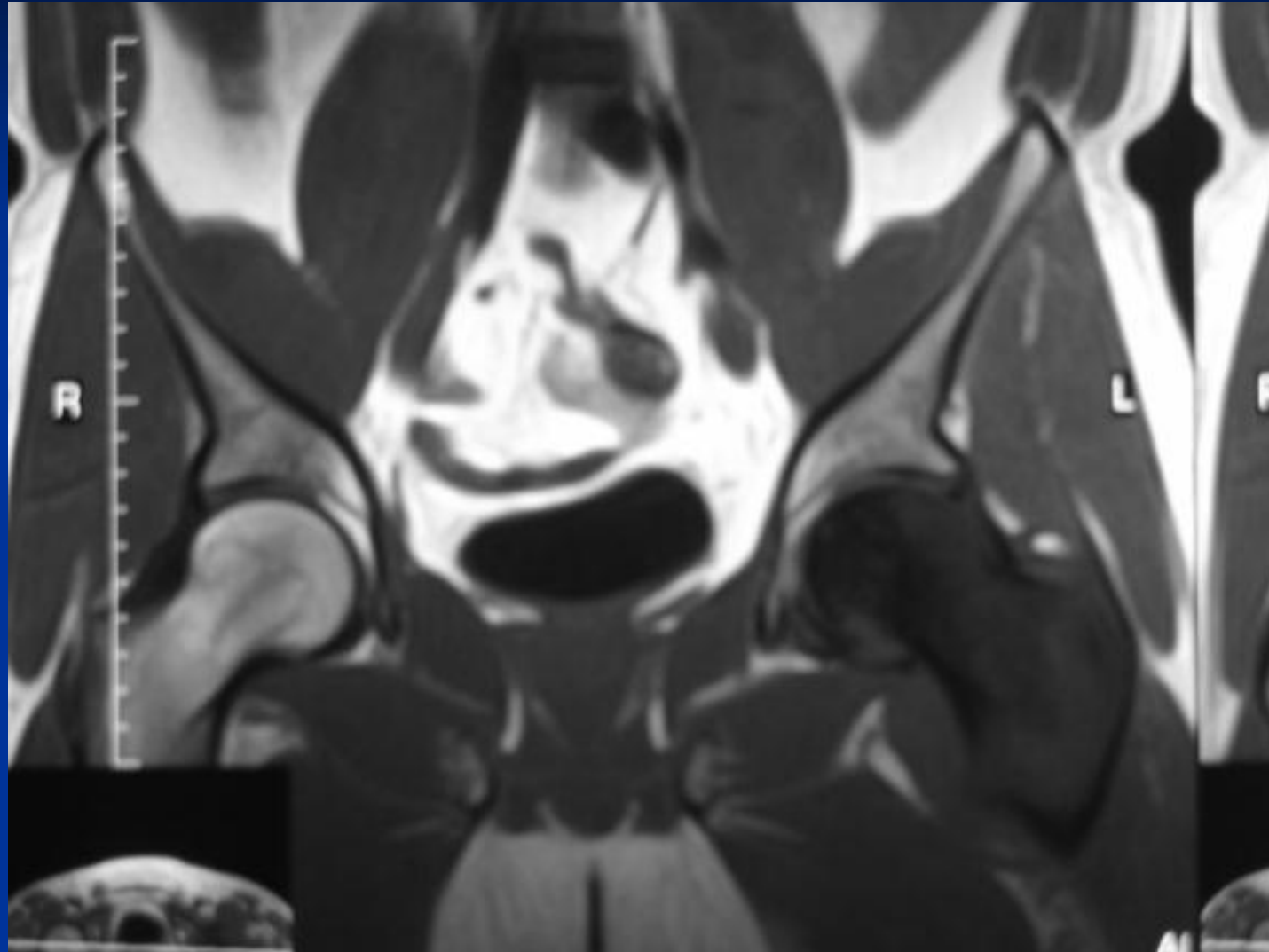

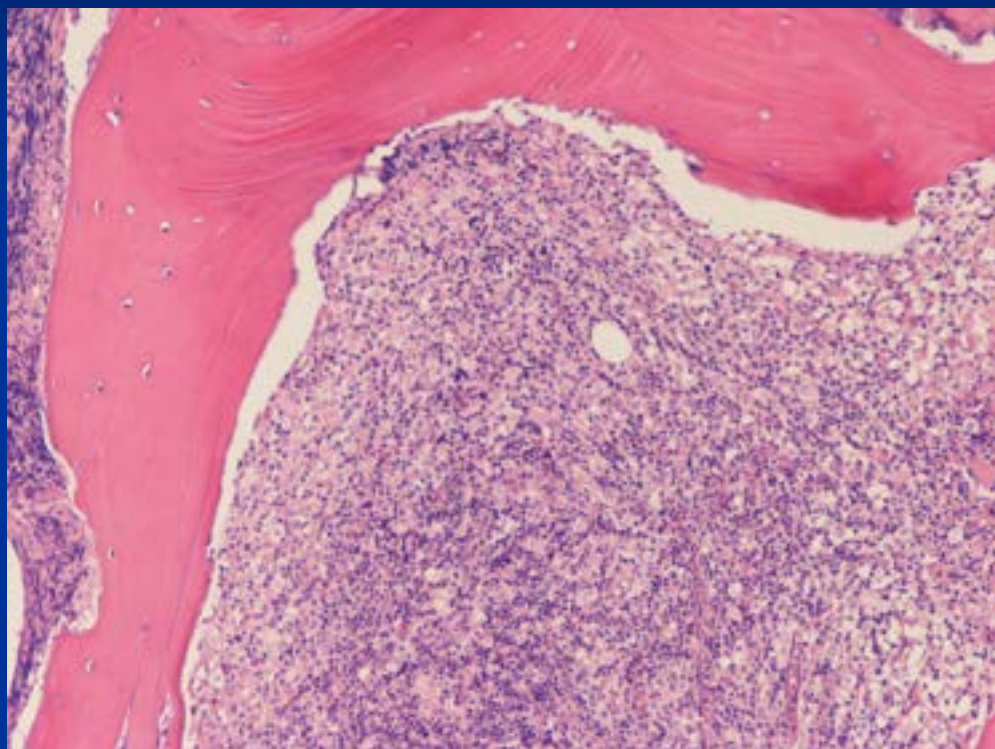

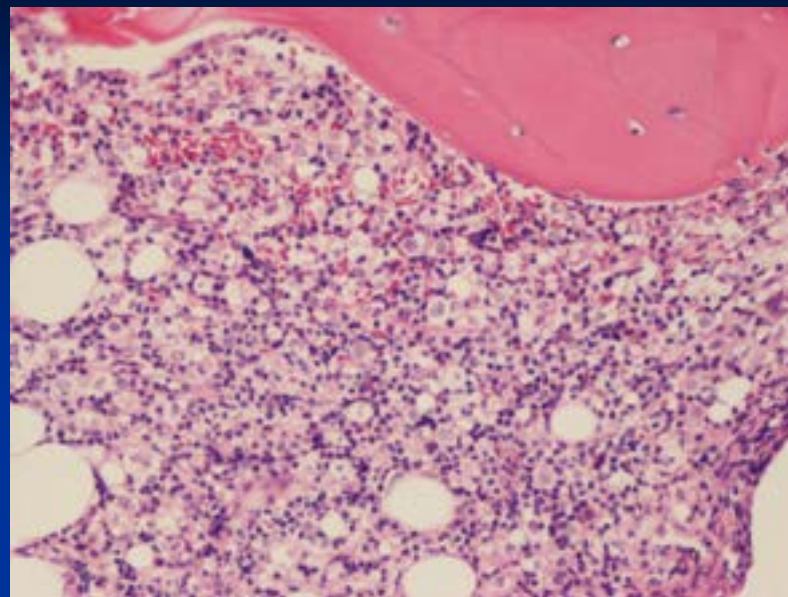

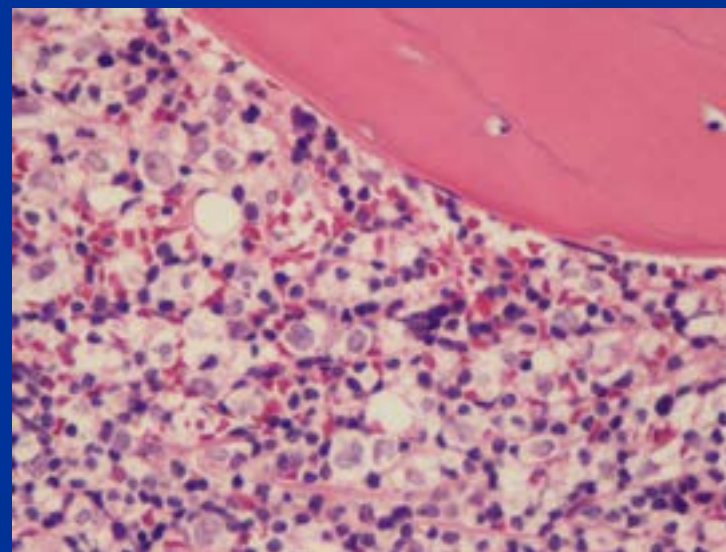

*Diagnosis Next

Wittig Orthopedic Oncology

Lymphoma



CASE #29

- 17 yo female
- Painful and enlarging right knee mass for 2 months

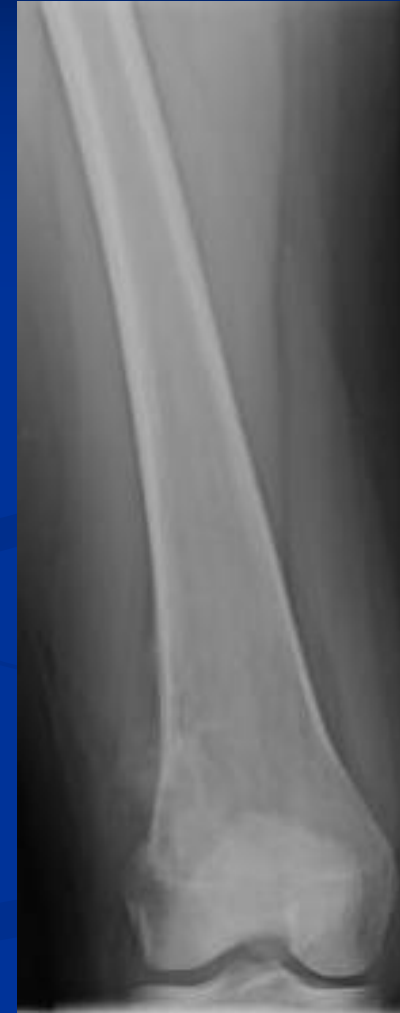



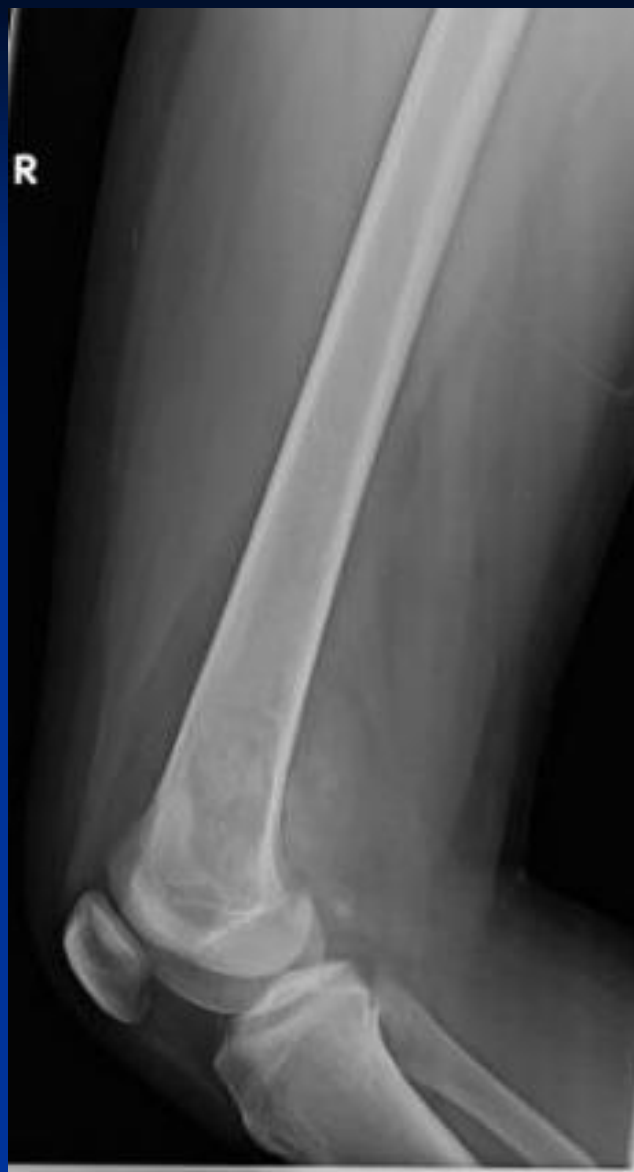

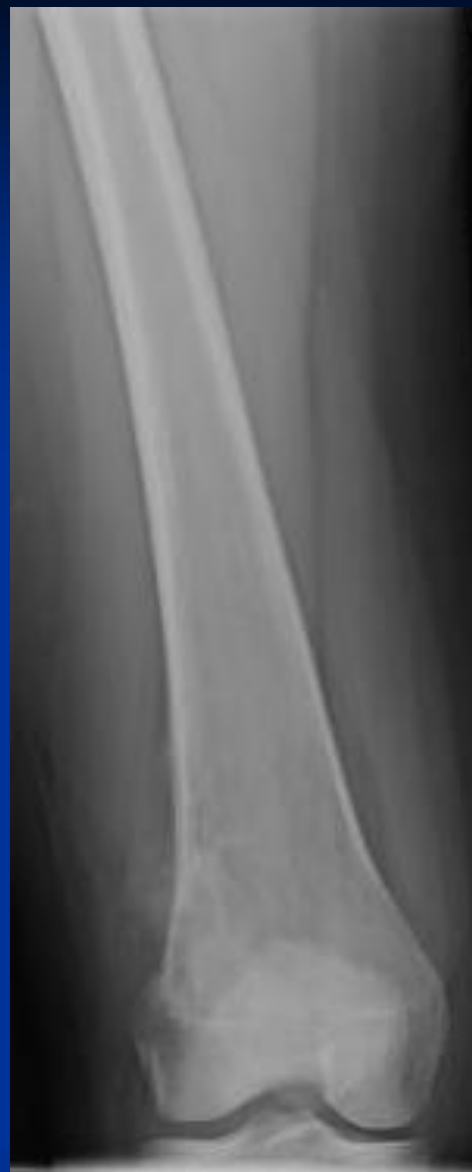

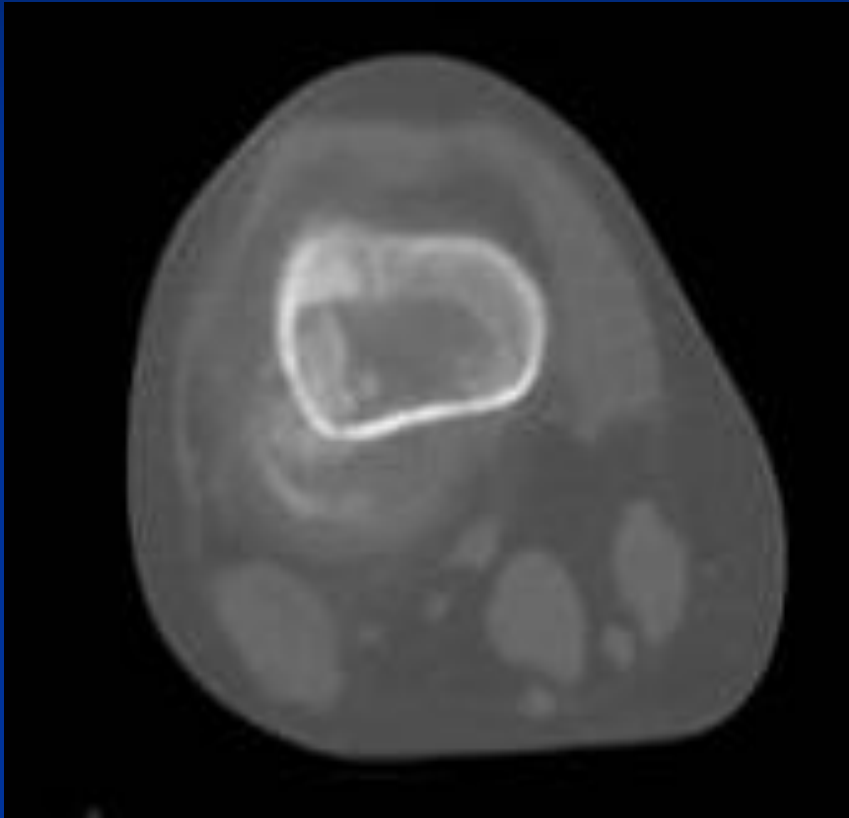

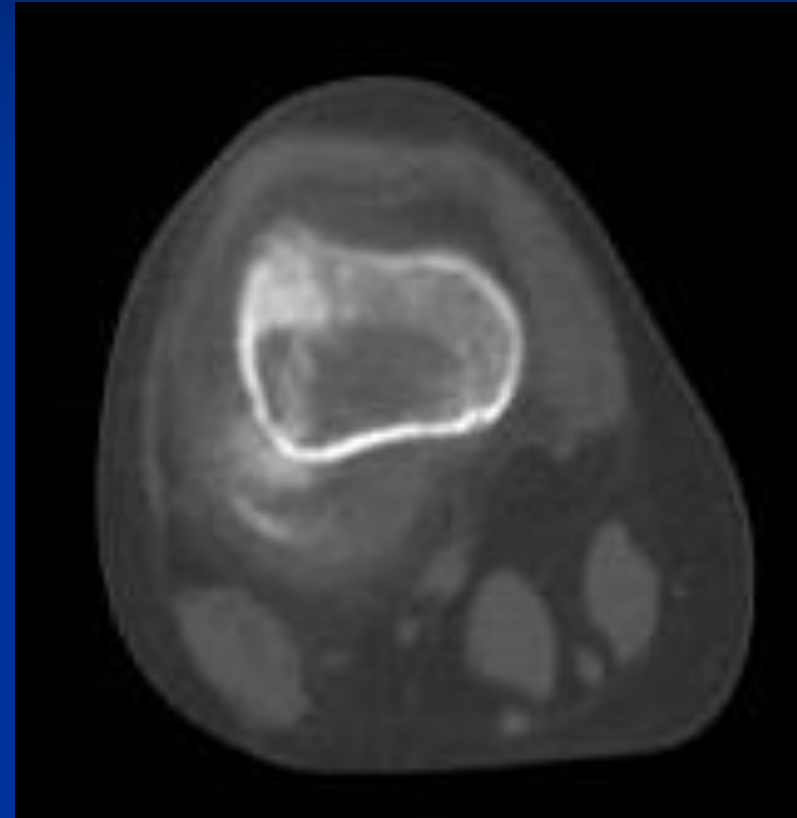



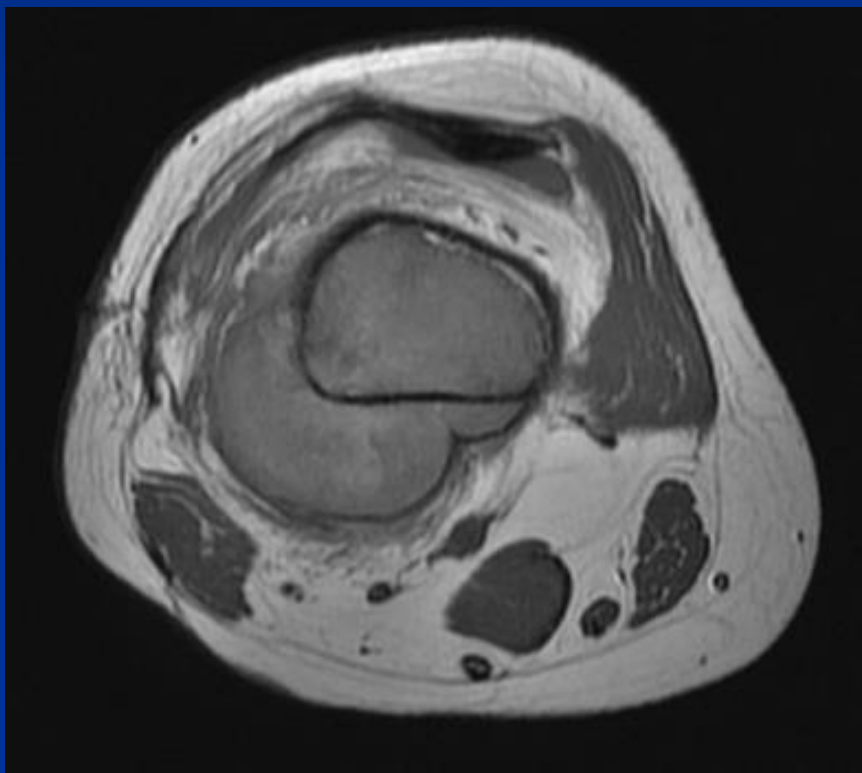

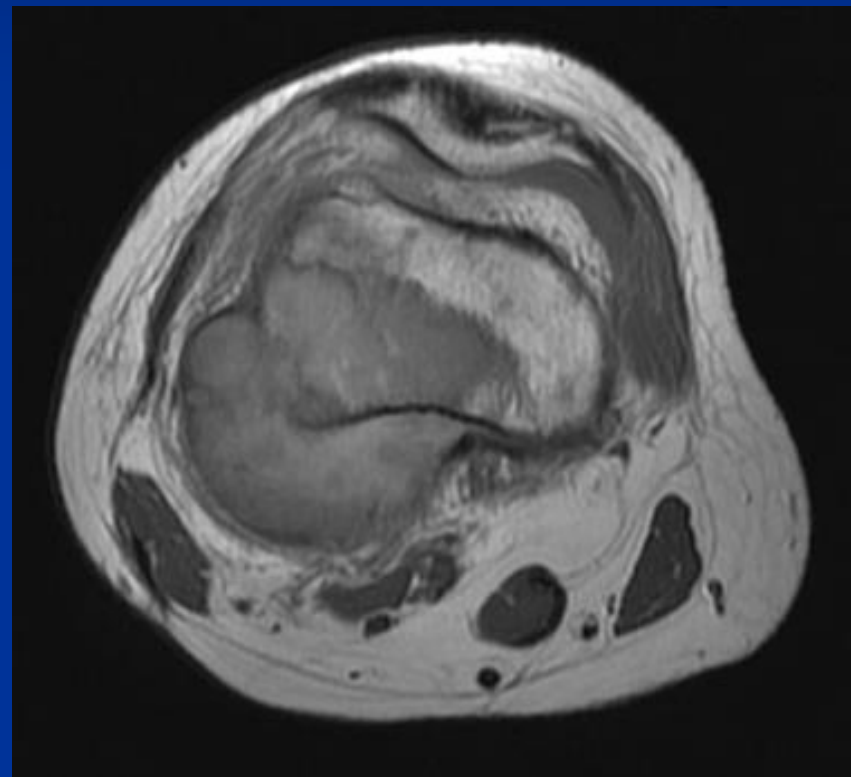

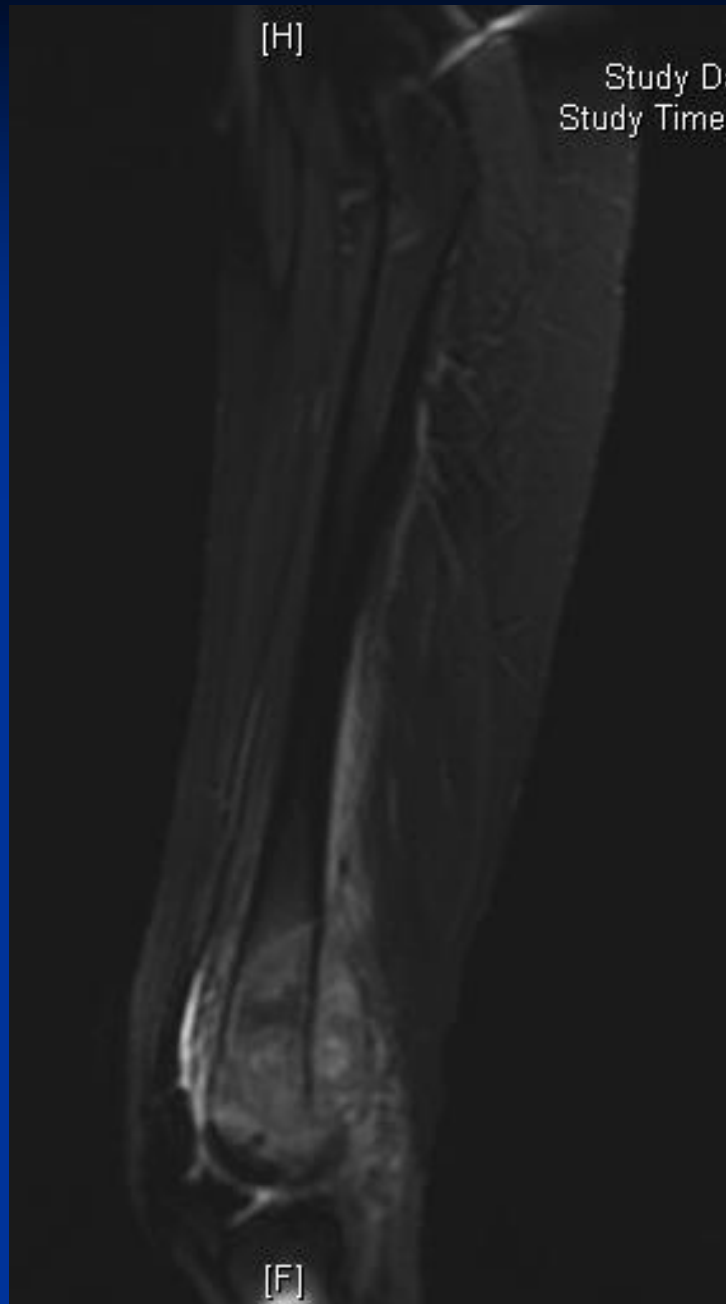

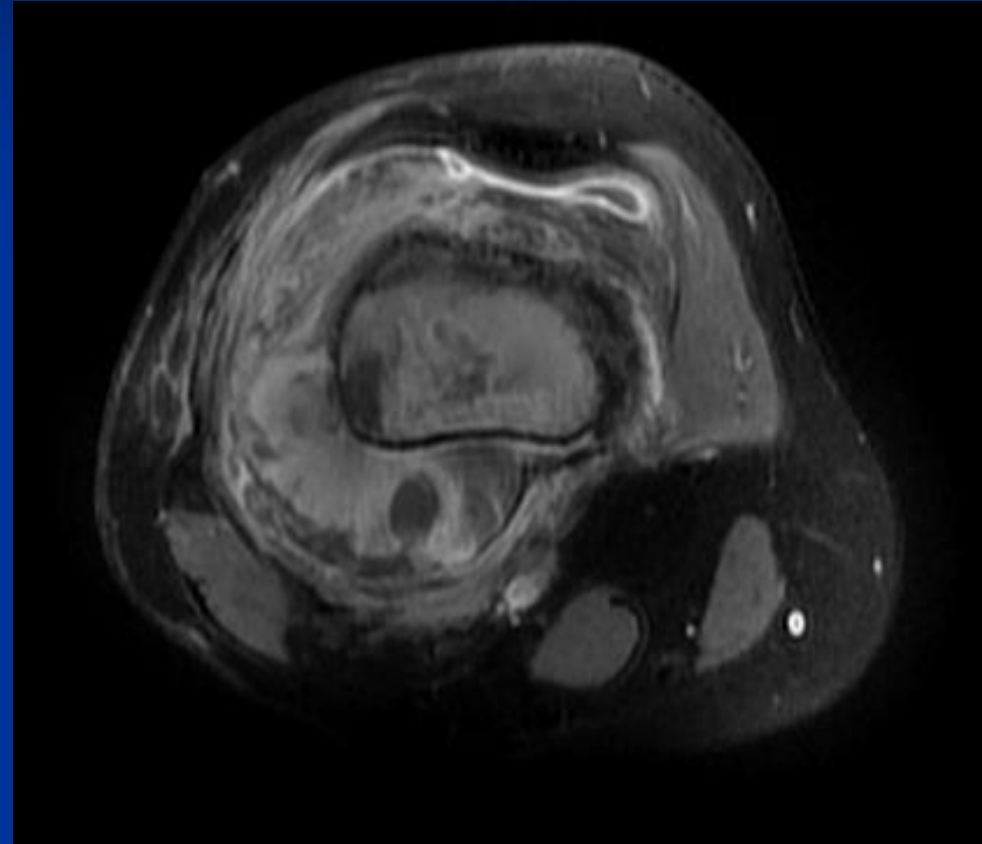



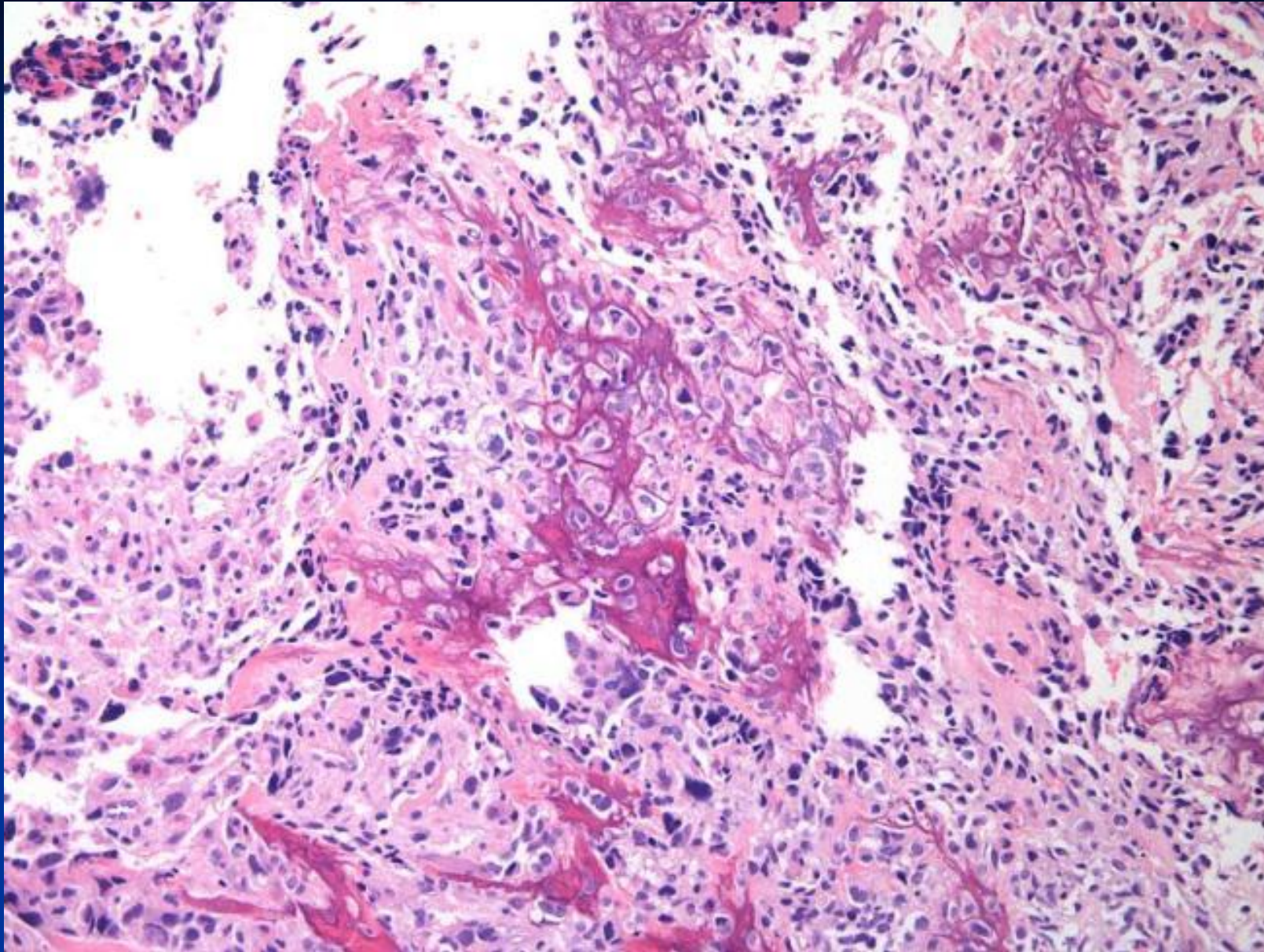



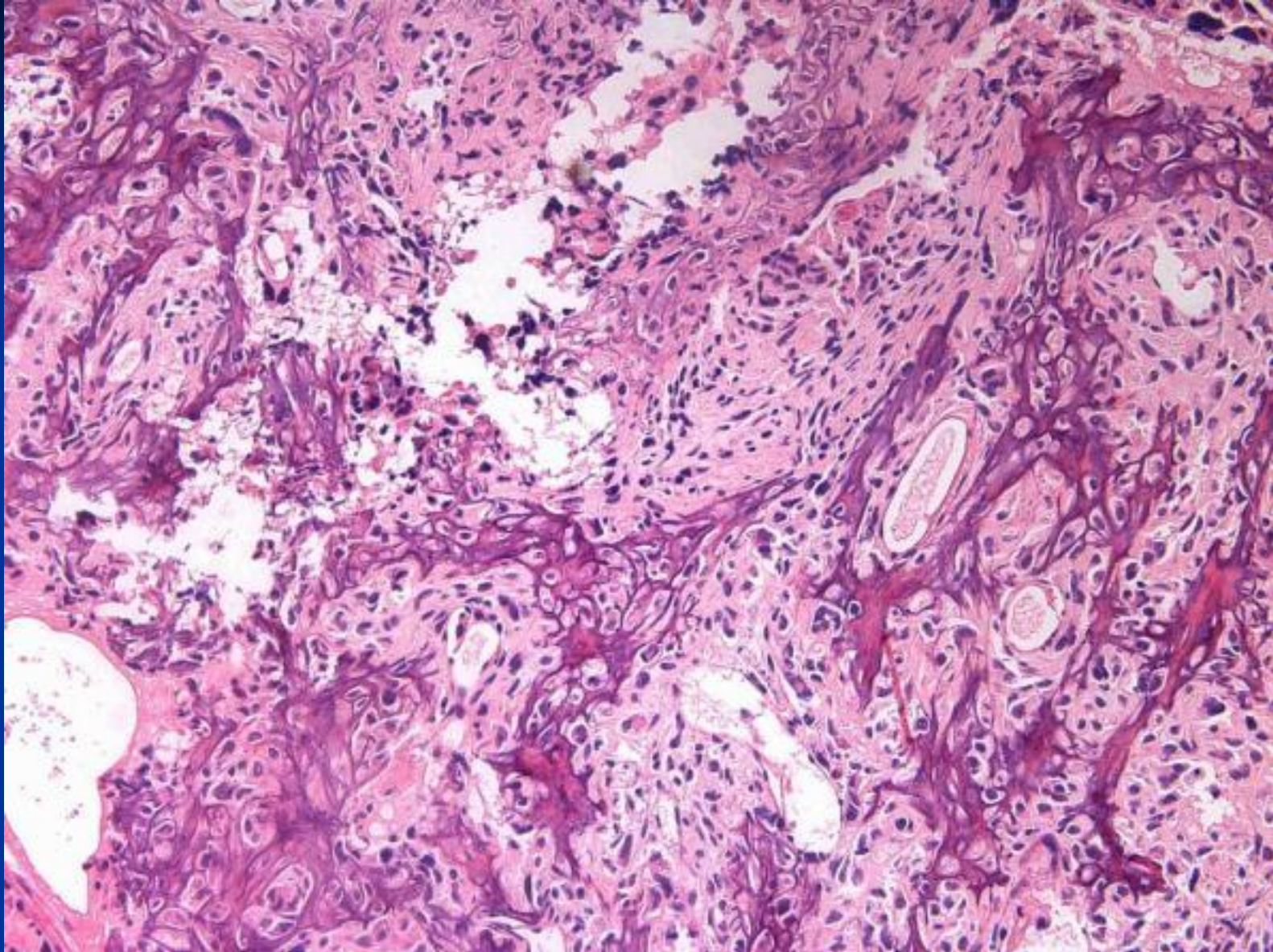



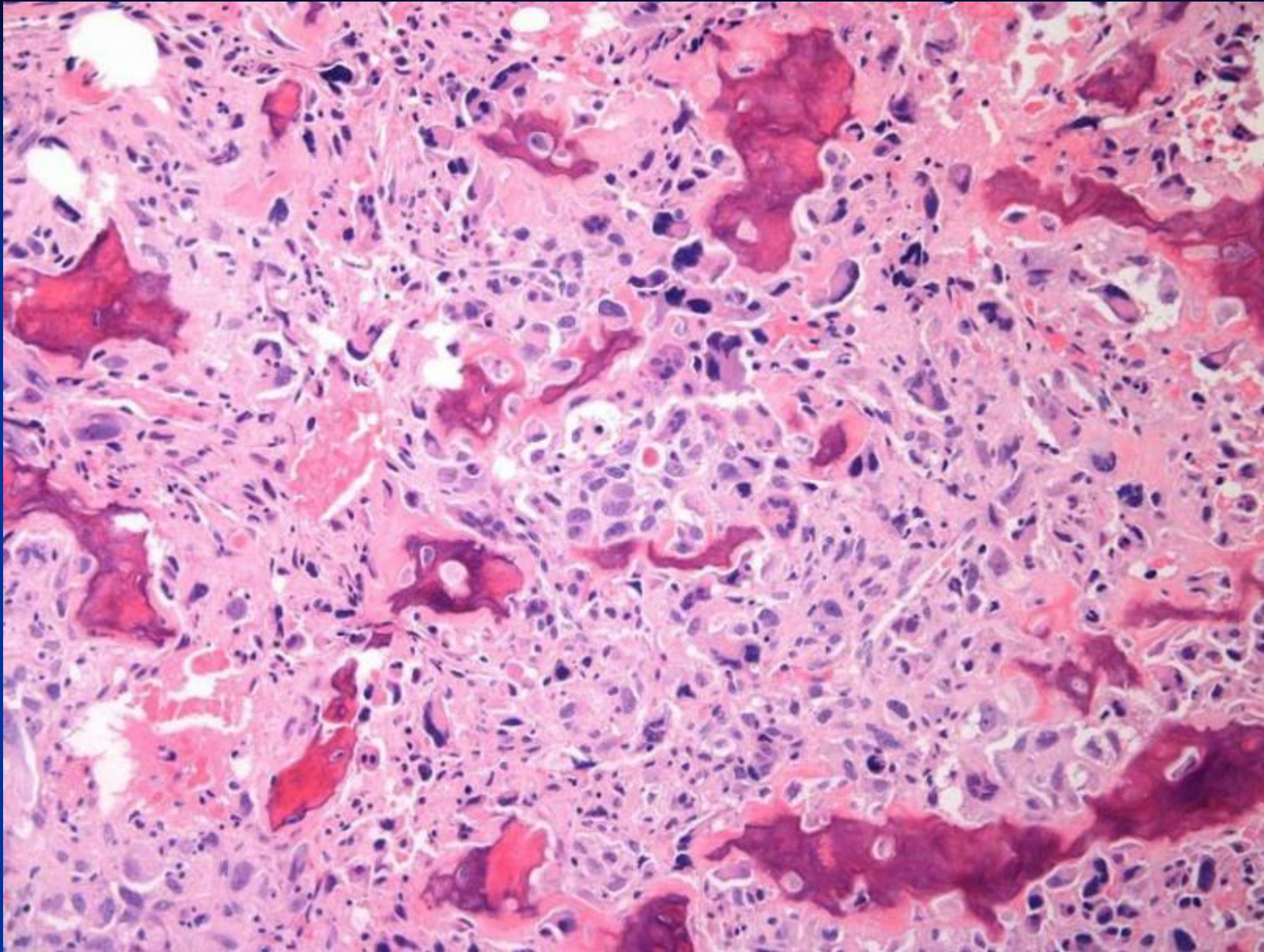



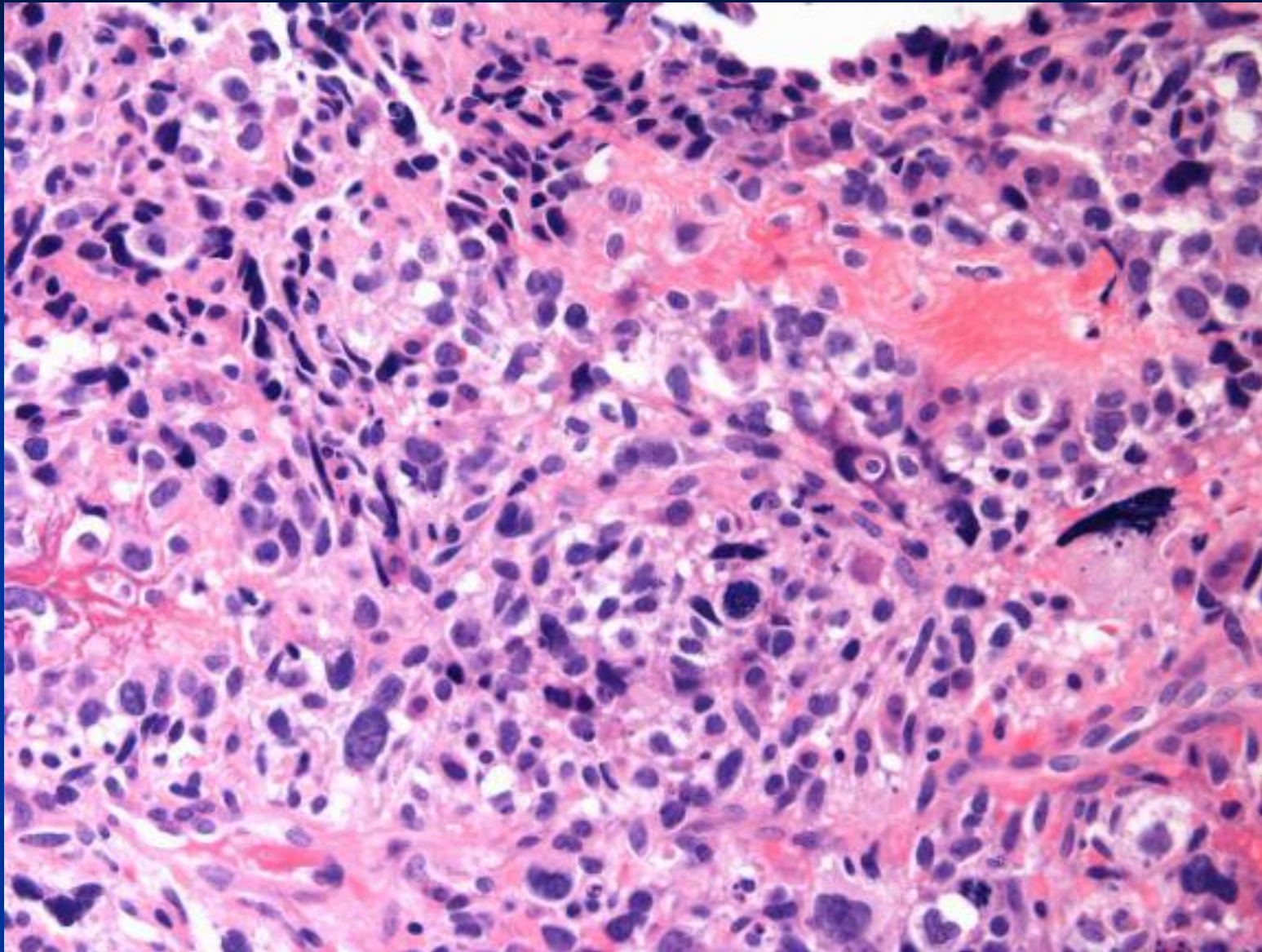

*Diagnosis Next

Wittig Orthopedic Oncology





Conventional High Grade Osteosarcoma





Thank You!
www.TumorSurgery.org

